Expert Reviews in Molecular Medicine

cambridge.org/erm

Pulmonary enteric adenocarcinoma: an overview

Raffaele Palmirotta[1], Domenica Lovero[1], Stella D'Oronzo[1,2], Annalisa Todisco[1], Valeria Internò[1], Fabio Mele[2], Luigia Stefania Stucci[1] and Franco Silvestris[1]

[1]Department of Biomedical Sciences and Human Oncology, University of Bari 'Aldo Moro', P.zza G. Cesare, 11 – 70124 Bari, Italy and [2]IRCCS-Istituto Tumori 'Giovanni Paolo II', Viale Orazio Flacco, 65, 70124 Bari, Italy

Review

Cite this article: Palmirotta R, Lovero D, D'Oronzo S, Todisco A, Internò V, Mele F, Stucci LS, Silvestris F (2020). Pulmonary enteric adenocarcinoma: an overview. *Expert Reviews in Molecular Medicine* **22**, e1, 1–9. https://doi.org/10.1017/erm.2020.2

Received: 2 September 2019
Revised: 7 February 2020
Accepted: 31 March 2020

Key words:
Clinicopathological findings; immunohistochemistry; mutation profile; pulmonary adenocarcinoma with enteric differentiation (PAED); pulmonary enteric adenocarcinoma (PEAC)

Author for correspondence:
Raffaele Palmirotta,
E-mail: raffaelepalmirotta@gmail.com

Abstract

Most commonly described as sporadic, pulmonary adenocarcinoma with enteric differentiation (PAED) is a rare variant of invasive lung cancer recently established and recognised by the World Health Organization. This tumour is highly heterogeneous and shares several morphological features with pulmonary and colorectal adenocarcinomas. Our objective is to summarise current research on PAED, focusing on its immunohistochemical and molecular features as potential tools for differential diagnosis from colorectal cancer, as well as prognosis definition and therapeutic choice. PAED exhibits an 'entero-like' pathological morphology in more than half cases, expressing at least one of the typical immunohistochemical markers of enteric differentiation, namely CDX2, CK20 or MUC2. For this reason, this malignancy appears often indistinguishable from a colorectal cancer metastasis, making the differential diagnosis laborious. Although standard diagnostic criteria have not been established yet, in the past few years, a number of approaches have been addressed, aimed at defining specific immunohistochemical and molecular signatures. Based on previously published literature, we have collected and analysed molecular and immunohistochemical data on this rare neoplasm, and have described the state of the art on diagnostic criteria as well as major clinical and therapeutic implications.

The analysis of data from 295 patients from 58 published articles allowed us to identify the most represented immunohistochemical and molecular markers, as well as major differences between Asian PAEDs and those diagnosed in European/North American countries. The innovative molecular approaches, exploring driver mutations or new gene alterations, could help to identify rare prognostic factors and guide future tailored therapeutic approaches to this rare neoplasm.

Introduction

Lung adenocarcinoma with enteric differentiation was described for the first time in 1991 by Tsao and Fraser who reported a 'primary well-differentiated pulmonary adenocarcinoma with enteric differentiation' after the histological examination of a lung nodule excised from the right upper lobe in a 40-year-old man. Microscope examination revealed typical features of differentiated small intestine epithelium including goblet, Paneth and enterochromaffin cells with ultrastructural features of 'numerous long and straight surface microvilli' (Ref. 1). After appropriate diagnostic procedures to exclude the intestinal origin of the neoplasm, the authors formulated the diagnosis of '*primary pulmonary adenocarcinoma with enteric differentiation*' (PAED) (Ref. 1).

Since then, several case reports have been published, highlighting the role of immunohistochemistry (IHC) to formulate a differential diagnosis between PAED and colorectal cancer metastases (Refs 2, 3, 4, 5, 6, 7, 8, 9, 10).

Based on these reports, PAED and 'pulmonary enteric adenocarcinoma' (PEAC) definitions, which are interchangeably used (Refs 11, 12), officially entered within the non-small-cell lung cancer (NSCLC) classification in 2011 according to the American Thoracic Society (ATS), the International Association for the Study of Lung Cancer (IASLC) and the European Respiratory Society (ERS) (Ref. 13). An international panel of thoracic surgeons, oncologists, pneumologists, pathologists and radiologists representing the three scientific societies established that this pathological entity could be defined by an entero-like morphology in more than 50% of tumour cells, together with the positive IHC staining for at least one of the major markers of intestinal differentiation, namely cytokeratin 20 (CK20), Caudal Type Homeobox (CDX2) and/or Mucin 2 (MUC2) (Refs 14, 15). The positive staining for Cytokeratin 7 (CK7) and Thyroid Transcription Factor-1 (TTF-1) in approximately half cases also favours the differential diagnosis (Refs 13, 14, 15, 16, 17).

In 2015, this NSCLC variant was included in the World Health Organization (WHO) classification of lung malignancies as a less frequent subtype of adenocarcinoma, separated from the more common lepidic, acinar, papillary, micropapillary or solid variants (Ref. 18).

To date, less than 300 cases have been globally described in the literature as case reports or small case studies and a distinctive IHC and molecular patterns of this rare tumour have not been identified yet (Refs 19, 20). Therefore, at present, the diagnosis of PAED or PEAC can

© The Author(s), 2020. Published by Cambridge University Press

CAMBRIDGE UNIVERSITY PRESS

be confirmed only after clinical and instrumental exclusion of primary colorectal malignancies by colonoscopy, computed tomography (CT) scan or ^{18}F-labeled fluoro-2-deoxyglucose (^{18}F-FDG) positron emission tomography (PET)-CT (Refs 18, 20, 21).

The difficulties related to the rarity of the neoplasm and the problematic differential diagnosis with the metastatic colorectal adenocarcinoma have also been addressed in our clinical experience, when a patient with an unusual cutaneous metastasis from a pulmonary enteric adenocarcinoma has come to our observation (Ref. 22). When carrying out a research of the scientific literature pertinent to the topic, we realised that most studies included reports of isolated or few cases, some others described sporadic cases as part of a larger series of lung cancers lacking detailed clinical information. The only studies with the highest numbers of patients (over 10) have been published in the last 3 years (Refs 11, 12, 19, 20, 23, 24, 25, 26). Based on this experience, in this paper, we summarised current researches on PAED, focusing on its IHC and molecular features as potential tools for differential diagnosis, prognosis definition and therapeutic strategy choice.

Methods

An extensive literature review of papers published until 25 January 2020, with no language limitations, was performed by using the PubMed, Scopus, ISI-Web of Science and Google Scholar databases (Ref. 27).

The keywords used for this research, alone or in combination, were: 'pulmonary enteric adenocarcinoma', 'PEAC', 'PAED', 'Primary pulmonary enteric adenocarcinoma', 'lung cancer', 'lung neoplasm', 'enteric differentiation', 'intestinal-type', 'primary pulmonary adenocarcinoma with enteric differentiation', 'lung intestinal adenocarcinoma' and 'intestinal-type adenocarcinoma'. Bibliographic references of the recovered articles were also reviewed and included in the analysis, if deemed relevant.

Data were analysed by using Student's *t*-test or one-way ANOVA with Bonferroni post-test, as appropriate. The Spearman test was used for correlation analysis. All tests were two-sided, and a *P*-value <0.05 was considered statistically significant. Statistical analysis was performed by using GraphPad Prism 5 software (GraphPad Software, La Jolla, CA, USA).

Pathogenesis and clinical features

Aetiology of PAED has not been totally clarified. Satoh *et al.* described the presence of common stem cells in the respiratory and gastrointestinal tract mucosae, which might explain the histological similarity between PAED and colorectal malignancies (Ref. 5). However, because of the rarity of this clinical-pathological entity, clinical information is sporadic and often fragmentary (Refs 11, 16, 19, 20, 24).

There seem to be no significant differences between PAED and conventional lung adenocarcinoma in terms of correlation with smoking status (Refs 11, 19). Moreover, PAED incidence in both sexes varies according to different studies (Refs 20, 24), although it is apparently higher in males. To this regard, Zhao *et al.* compared a cohort of 28 PAED patients with 92 subjects diagnosed with invasive lung adenocarcinoma (IAC), and found a significantly higher proportion of males (76 versus 50%, $P = 0.008$), with a higher mean age (64.8 ± 8.6 versus 60.9 ± 8.9, $P < 0.05$), greater tumour size ($P = 0.001$) and tumour stage ($P < 0.05$) in the former, as compared with the latter, at the time of diagnosis. No significant differences were found in terms of cancer localisation (i.e. central or peripheral) within the lung, nor with the presence of lymph node metastases (Ref. 19). The most common clinical presentation is with dry cough, fever, chest/back pain and haemoptysis (Refs 16, 19).

Radiological examination of PAED usually shows solid lung masses (>3 cm) without ground-glass opacity. Other radiological findings (e.g. spiculation, pleural effusion or indentation) can be similarly detected in PAED and primary pulmonary IAC samples (Ref. 19). Moreover, Bian *et al.* found no significant differences when comparing CT scans from 13 PAED cases with 27 patients with metastatic colorectal cancer (MCC) (Ref. 11).

Circulating tumour markers associated with PAED differ from those released by conventional lung adenocarcinoma. Indeed, PAED is more frequently associated with an increase in serum carcinoembryonic antigen (CEA) and carbohydrate antigen (CA)19-9, whereas rising of cytokeratin 19 fragment (CYFRA) 21.1 or neuron-specific enolase levels is unusual (Refs 19, 20).

Scarcity of data from the literature makes it difficult to define PAED prognosis, as compared with NSCLC. Recently, Feng *et al.* analysed 30 patients with PAED and described that those whose tumour size was ≤5 cm had longer overall survival, whereas patients with CK20-positive and CDX2-negative tumours had a better prognosis ($P < 0.05$). There was no evident correlation between the mutational status of EGFR and clinical outcome. Furthermore, a comparison of median overall survival between PAED patients and those with conventional pulmonary adenocarcinoma did not reveal any statistically significant difference (Ref. 24).

As previously described, primary PAED diagnosis can be endorsed by excluding gastrointestinal malignancies through colonoscopy, CT or PET-CT scans (Refs 13, 14, 15, 18, 28). IHC and molecular diagnostics are emerging as promising and more specific tools to formulate the differential diagnosis, whereas the occurrence of both PAED and synchronous or metachronous colorectal cancer is uncommon, although still possible (Refs 8, 17, 29, 30).

Nowadays, a standard treatment regimen for PAED has not been established yet. Owing to the morphological and IHC similarity with MCC, many authors attempted the administration of chemotherapy regimens approved for colorectal cancer treatment, mainly based on oxaliplatin, 5-fluorouracil and/or irinotecan combinations, such as mFOLFOX6, XELOX or FOLFIRI, without the significant benefit (Refs 31, 32). However, a partial therapeutic response was reported in a patient treated with the first-line chemotherapy with FOLFOX regimen for a perihilar pulmonary mass and a brain metastasis in the left frontal lobe, developing 11 years after primary PAED diagnosis (Ref. 31).

On the other hand, chemotherapy regimens licensed for the advanced NSCLC, including taxanes, gemcitabine or carboplatin, seem to be more effective in terms of response rates (Refs 29, 32).

Advances in the molecular characterisation of PAED will certainly improve the knowledge of its pathogenesis, leading to the identification of novel potential targets for personalised therapy (Refs 20, 23). For instance, Chen *et al.* hypothesised an intrinsic resistance of these tumours to tyrosine kinase inhibitors, because of the high percentage of KRAS mutations, while suggesting a potential higher responsiveness to immunotherapy, in relation to the presence of defective mismatch repair (MMR) and high tumour mutational burden (TMB) (Ref. 20). More recently, Jurmeister *et al.* confirmed for the first time the potential eligibility for treatment with immune checkpoint inhibitors in PAED patients, according to the validated presence of a high TMB but also of the membranous PD-L1 staining positivity in the tumour cells of PAED (Ref. 33). Furthermore, the same authors, based on the identification of the amplification of the *RICTOR* gene in PAED samples, suggested a potential therapeutic approach with mTORC1/2 inhibitors in these patients (Ref. 33).

Clinical trials need to be thus addressed to answer these questions and establish appropriate and more effective therapeutic approaches.

https://doi.org/10.1017/erm.2020.2 Published online by Cambridge University Press

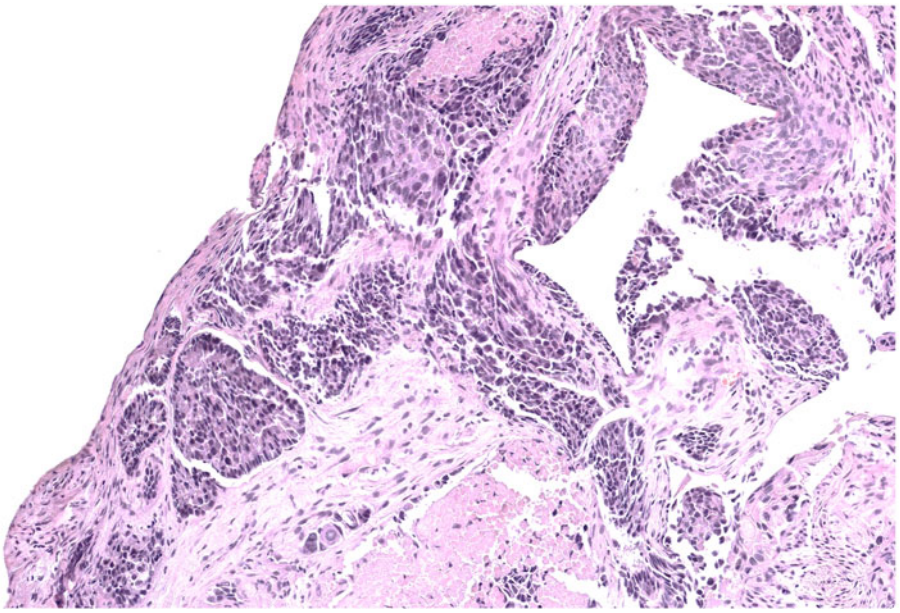


Fig. 1. Representative image of a moderately differentiated enteric adenocarcinoma infiltrating the bronchial mucosa (EE 20x).

Histopathological features

Macroscopically, PAED usually presents as a peripheral, well-delimited nodular lesion with or without central scar (Ref. 5).

Histological examination shows, in contrast to the monomorphic features of colorectal cancer metastases, a peculiar intratumour heterogeneity with cells that may express both colonic and lung cancer distinctive markers. However, in order to formulate a PAED diagnosis, the identification of 'entero-like' cells in more than half tumour sample is mandatory (Refs 13, 14, 15).

Microscopy examination shows tumour cells resembling the colorectal cancer with back to back angulated acinar structure (Fig. 1). Also, tumour cells appear cuboidal or tall columnar, exhibiting nuclear pseudo-stratification without significant globet cell differentiation. Necrotic debris and central necrosis may be occasionally found, whereas poorly differentiated tumours may have a more solid pattern (Refs 3, 20) (Table 1).

PAED cells might be distinguished from MCC and conventional lung adenocarcinoma even at the cytological observation. Indeed, Satoh *et al.*, by evaluating cytological samples deriving from seven cases of PAED, 10 pulmonary adenocarcinomas and 10 patients with MCC, found that the presence of specific tumour cell features such as cluster formation, tendency to overlap and adhesion, together with typical nuclear characteristics (i.e. irregular shape, thick nuclear membrane, presence of nucleoli and intranuclear cytoplasmic inclusion) could facilitate the differential diagnosis (Ref. 5). Indeed, the authors found that PAED was characterised by a low degree of cell stratification, weak adhesiveness and low frequency of palisade or gland structures. On the other hand, pulmonary adenocarcinoma samples mainly include cuboidal or round cells, whereas MCC exhibited cells with hyperchromatic and condensed nuclear chromatin, organised into palisade or gland structures (Ref. 5) (Table 1).

Although PAED characterisation by IHC has been largely investigated, no univocal features have been described to date. At present, positive staining for at least one of the typical colon markers (CDX2, CK20 and MUC2) is necessary to confirm PAED diagnosis. Markers of lung differentiation, such as Cytokeratin 7, Transcriptional Thyroid Factor 1 and Napsin-A, are expressed in approximately 50% of cases, but their negativity does not exclude PAED diagnosis (Refs 13, 20, 31, 34) (Table 1).

Chen *et al.* reviewed 129 cases of PAED describing that the rate of positive staining for CDX2 (79.1%) was higher than CK20 one (48.1%), whereas the pneumocyte markers CK7 and TTF1 were found expressed in 89.9 and 40.3% of cases, respectively. Moreover, the authors demonstrated, by comparing 129 PAED samples with 50 colorectal cancers, that the concomitant positive IHC staining for CK7 and CDX2 was both highly sensitive (71.3%) and specific (82%) to differentiate PAED from colorectal malignancies (Ref. 20).

Interestingly, Feng *et al.* identified CDX2 and CEA as the frequently expressed markers (86.6 and 93.3% respectively), whereas CK20 was found only in 30.0% of cases. In addition, a statistically significant correlation between CK20-positive/CDX2-negative staining and longer overall survival was found (Ref. 24).

On the other hand, Zhao *et al.* analysed 28 cases of PEAC and showed Villin as the most frequently expressed markers (89.2%), followed by CK7 (66.6%), CDX2 (57.1%), CK20 (36.0%), TTF1 (35.7%) and Napsin A (23.0%) (Ref. 19). Moreover, Lin *et al.* confirmed the frequent expression of Villin (80.0%), but found discrepant data for the other markers (CDX2: 90.0% of expression rate, CK20: 70.0%; CK7: 30.0%; TTF1: 30.0%; Napsin A: 25%) over a series of 11 cases (Ref. 23).

Further IHC markers have been recently investigated, including Cadherin-17 (CDH17) and SATB homeobox 2 (SATB2), that were described as having a high specificity and sensitivity to distinguish PAED from MCC (Ref. 11).

Meanwhile, another study including eight samples of PAED detected a low positivity for SATB2 (12.5%) in the absence of β-Catenin expression, whose levels were found contrariwise high in MCC (100 and 55%, respectively) (Ref. 35).

The biggest series of PAED has been described by Nottegar *et al.*, who found the co-expression of CK7 and CDX2 in all the analysed samples ($N = 46$), even if on small biopsies. Once a score was attributed to CDX2, an inverse relationship was observed between this marker and the presence of pneumocyte markers TTF1, Napsin A and surfactant protein-A (SP-A), which were detected in about 50% of cases (Ref. 12).

Hence, despite the increasing incidence of PAED, there are still concerns associated with its differential diagnosis from MCC. In this regard, five senior pathologists have been asked in a recent study to formulate a blinded diagnosis of 15 PAED and four MCC samples. In all cases, at least one of the pathologists formulated a wrong diagnosis, with error rates ranging from 20 to 60%. It is of note that one single case of lung metastasis from colorectal

https://doi.org/10.1017/erm.2020.2 Published online by Cambridge University Press

Table 1. Main differences between PAED and colorectal metastasis

	PAED	Colorectal cancer metastasis	References
Histological features	The enteric pattern (>50%) consists of glandular, acinar and/or papillary structures back-to-back angulated, sometimes with a cribriform pattern, lined by tumour cells that are mostly tall-columnar with nuclear pseudostratification. Intra-tumour heterogeneity with some component that resembles primary lung adenocarcinoma such as lepidic growth. Sometimes luminal necrosis, prominent nuclear debris, goblet and Paneth cells. Poorly differentiated tumours may have a more solid pattern.	Monomorphic features of moderately to highly differentiated adenocarcinomas, with relatively large glandular lumen and tall epithelial cells.	(Refs 3, 12, 13, 14, 15, 19)
Cytologic features	Cohesiveness: weak to moderate Cell arrangement in clusters of palisades and glandular structures: low Overlapping: low-grade degree Chromatin pattern: pale and finely granular to finely reticular	Cohesiveness: strong Cell arrangement in clusters of palisades and glandular structures: moderate Overlapping: high-grade degree Chromatin pattern: hyperchromatic and granular to coarsely condensed	(Refs 2, 5)
Immunohistologic features	At least one immunohistologic marker of enteric differentiation (CDX-2, CK20, or MUC2). Consistent positivity for CK7 and expression of TTF-1 in approximately half the cases. CK7-negative cases may occur.	Commonly positive for CK20 and CDX-2. SATB2 and CDH17 positive. CDX-2 is reduced or absent in most poorly differentiated colorectal carcinomas. Rarely positive for CK7, Napsin-A and TTF1.	(Refs 11, 13, 14, 15, 25)
KRAS	38.5%	40.5%[a]	This study, (Ref. 66)
BRAF	2.0%	10.7%[a]	
EML4-ALK	9.4%	<0.1%[a]	
EGFR	13.0%	1.7%[a]	
NRAS	2.0%	3.9%[a]	
ERBB2	22.5%	3.4%[a]	
MMR	32.4%	12.1%[a]	

[a]Data extrapolated from cBioPortal for Cancer Genomic (https://www.cbioportal.org/) analysing 533 colorectal cancer metastases samples from the 'Metastatic Colorectal Cancer (MSKCC, Cancer Cell 2018)' dataset.

cancer was erroneously classified by all pathologists as a primary pulmonary tumour (Ref. 26).

Genomic assessment

Although a genomic assessment of PAED has not been extensively performed, current evidence suggests that a high degree of molecular heterogeneity characterises these tumours, as compared with conventional lung adenocarcinoma.

In most case reports, the authors focused on those genes, such as *EGFR*, *KRAS* and *EML4-ALK*, that are commonly investigated in lung adenocarcinoma patients (Refs 21, 36, 37). For instance, in 2014, Wang *et al.* evaluated the mutational status of *EGFR* and *KRAS* genes, as well as *EML4-ALK* translocations, in nine PAED that were compared with 20 MCC and 20 typical primary adenocarcinomas. Although PAED samples did not harbour *EGFR* mutations, the latter were detected in 30% of typical adenocarcinomas, whereas *KRAS* mutations were found only in two MCC samples and one case of typical adenocarcinoma, confirming the different pathogenesis of these malignancies (Ref. 16).

Conflicting data came also from subsequent studies. Nottegar *et al.* identified *KRAS* mutations in four out of eight PAED samples, with a concomitant *PIK3CA* gene mutation and *EML4-ALK* translocation in one case; no mutations were detected in *EGFR*, *BRAF* and *NRAS* (Ref. 38).

Zhao *et al.* described a different incidence of *EGFR* and *KRAS* mutations (10 and 12.5%, respectively) over a case series including 28 PAED (Ref. 19). Canney *et al.* reported the case of a patient carrying a germline mutation of the *hMSH2* who developed a right colon adenocarcinoma and two metachronous lung lesions. One of the lung nodules was histologically analysed and turned out as an intestinal-type lung adenocarcinoma with the loss of MSH2 and MSH6 proteins, leading the authors to hypothesise that it could represent a rare tumour variant in the HNPCC spectrum (Ref. 8). Several subsequent studies confirmed the presence of somatic *MMR* genes mutations in PAED lesions (*MSH2*, *PMS2*, *MSh6* and *MLh1*) (Refs 20, 23, 25).

A recent work by Chen *et al.* (Ref. 20) analysed 129 cases of PAED, including 111 from previous literature; the authors described *KRAS* as the most commonly mutated gene (48%), whereas no mutations in *EGFR* and *BRAF* were detected, in agreement with previous data from Nottegar *et al.* (Refs 12, 38). Four out of five patients analysed (80%) harboured *MMR* alterations, whereas two out of five patients exhibited amplification and/or mutations of *ERBB2*. The authors also detected a higher TMB in PAED samples, as compared with conventional lung adenocarcinoma (Ref. 20), suggesting a potentially higher sensitivity to immunotherapy of the former (Ref. 39).

Thanks to the advent of advanced nucleic acid sequencing technologies, new opportunities emerged to delineate the molecular profiles of most malignancies, which provide useful for differential diagnoses as well as to define prognosis and susceptibility to therapy (Ref. 40).

In 2017, Lin *et al.* performed, by using a panel of 170 oncogenes and anti-oncogenes, a targeted next-generation sequencing analysis on seven PAED samples, and identified frequent mutations in ALK/ROS1 (71%), MMR genes MSH2/MSH6 (42%) and TP53 (57%) (Ref. 23).

https://doi.org/10.1017/erm.2020.2 Published online by Cambridge University Press

A similar approach was employed by Zhang *et al.* by applying a larger panel of 259 genes on 13 cases of PAED. Interestingly, the authors described in about 75% of cases the presence of typical NSCLC driver mutations in *EGFR*, *ALK* and *ERBB2* genes. The same gene panel was applied to 15 pulmonary metastases from colorectal carcinoma and five primary colorectal tumours, showing in 91% of cases typical driver mutations of this neoplasm (in *APC*, *KRAS*, *NRAS*). These findings allowed to draw up a possible algorithm suitable for differential diagnosis (Ref. 25).

More recently, Jurmeister *et al.* have employed a commercial panel, including 22 genes associated with colorectal and lung cancer, together with a methylation and a copy number analysis, in 15 PAEDs. They showed that *KRAS* and *TP53* were the most frequently mutated genes, at a frequency of 60 and 33%, respectively, whereas the gain of 1p (53%) and 20q (53%) and the loss of 3p (66%) and 1q (53%) were the main chromosomal alterations. Furthermore, the authors demonstrated that the study of methylation patterns, mainly involving *CACNB2*, *HOXA9*, *HOXD1*, *HOXD8*, *RNLS*, *FAD* and *KRT7* genes, may differentiate molecular alterations of PAED from colorectal adenocarcinomas ones (Ref. 26). In a further interesting recent study, the same research group Jurmeister *et al.*, using a gene panel covering 404 cancer-related genes on seven PAED samples, observed *TP53* and *KRAS* mutations in six and three specimens respectively, whereas all the samples showed a high TMB (16.8 mutations per megabase). Furthermore, the immunohistochemical analysis indicated that all six samples showed high proliferation rates in Ki-67 and three samples showed membranous PD-L1 staining in tumour cells. These data, although preliminary, indicated for the first time the possibility of a treatment with immune checkpoint inhibitors for patients with PAED. Moreover, the finding in two samples of a *RICTOR* gene amplification induces the authors to hypothesise a potential therapeutic use of mTORC1/2 inhibitors in these patients (Ref. 33).

Finally, using a 47-microRNA (miRNA) cancer-specific array on a PAED patient, Garajová *et al.* found a signature which turned out similar to that expressed by NSCLC, but different from that of colorectal cancer. Interestingly, some miRNAs associated with tumour aggressiveness (miR-31*, miR-126*, miR-506, miR-508-3p and miR-514) showed a partial overlapping with the profile expressed by the pancreatic ductal adenocarcinoma (Ref. 30).

Analysis of literature data

The review of the literature allowed to identify 295 patients (116 males, 90 females and 89 subjects without gender information) from 58 published articles. For each patient or group of patients, when possible, demographic data, ethnicity, IHC and mutational analysis results were extrapolated, transcribed into excel sheet and categorised. The patient mean age was 63.24 years (range: 25–81).

Most studies were single-case reports or small patient series (Refs 1, 2, 3, 4, 5, 6, 7, 8, 9, 10, 16, 17, 21, 22, 29, 30, 31, 32, 34, 35, 36, 37, 38, 41, 42, 43, 44, 45, 46, 47, 48, 49, 50, 51, 52, 53, 54, 55, 56, 57, 58, 59, 60, 61) whereas sporadic cases were also described within larger studies on lung cancer, from which it was not always possible to retrieve demographic and clinical information (Refs 62, 63, 64, 65).

The studies involving more than 10 patients are relatively recent and date back to the last 3 years, suggesting the increasing interest towards this clinical entity (Refs 11, 12, 19, 20, 23, 24, 25, 26), whereas the largest study included 46 subjects (Ref. 12).

According to the published studies, most patients with PAED diagnoses were Asian (185/295 subjects, among whom 132 came from China, 43 from Japan and 10 from Korea) followed by European + North America patients (103/295, including 63 from Italy), whereas only seven cases were described in Africa and Brazil (Supplementary Table 1).

We found that the most represented IHC markers were CEA (93.5%), CK7 (81.8%), CDX2 (80.7%) and Villin (76.6%), whereas a minor expression was observed for MUC5A5 (47.8%), CK20 (47.0%), SP-A (42.1%), MUC2 (37.4%), TTF1 (35.4%) and Napsin A (28.7%) (Fig. 2).

We also recorded the majority of mutations in *KRAS* (38.5%, $N = 148$), *MMR* (32.4%, $N = 34$), *ERBB2* (22.5%, $N = 40$) and *EGFR* (13.3%, $N = 184$) genes, whereas the translocation of *EML4-ALK* was detected in 9.4% of cases ($N = 117$). Less common were *BRAF* (2.0%, $N = 102$) and *NRAS* (2.0%, $N = 49$) mutations (Fig. 3).

Using cBioportal for Cancer Genomic (https://www.cbioportal.org/), we have subsequently compared these latest results with data extrapolated from 533 colorectal cancer metastases samples from the dataset '*Metastatic Colorectal Cancer (MSKCC, Cancer Cell 2018)*' (Refs 66, 67).

The analysis showed a higher frequency of alterations in PAEDs compared with colorectal cancer metastases for the *EGFR* (13.0 versus 1.7%), *ERBB2* (22.5 versus 3.4%), *EML4-ALK* (9.4 versus <0.1%) genes and *MMR* (32.4 versus 12.1%) genes. The mutation frequencies were relatively similar for *KRAS* (38.5 versus 40.5%) and *NRAS* (2.0 versus 3.9%) and lower for *BRAF* (2.0 versus 10.7%) genes (Table 1).

Recent evidence supports the association between patient ethnicity and NSCLC features (Refs 68, 69, 70), suggesting that both racial and environmental factors may drive cancer molecular alterations, and justify its heterogeneous clinical evolution.

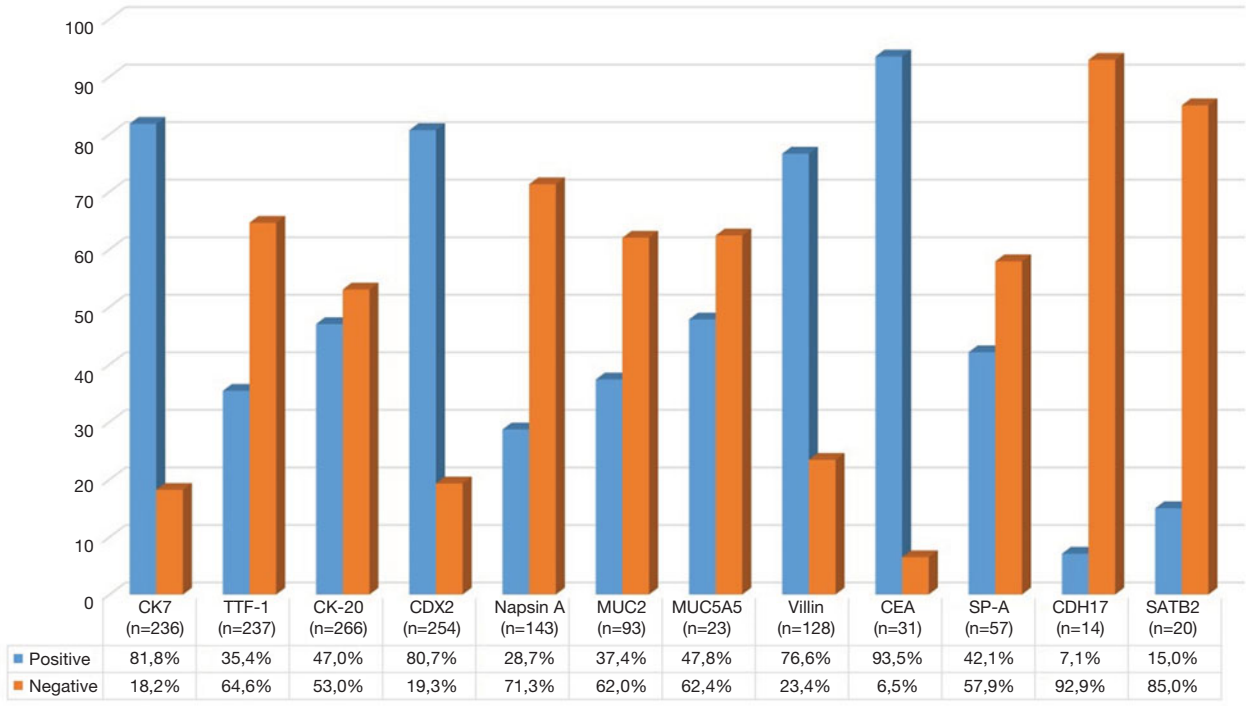
In this context, we analysed the potential differences between PAEDs diagnosed in Asia and those reported in European/North American countries. As shown in Table 2, most PAED cases (185/295) were described in Asia, whereas gender distribution was identical in the two groups. The mean age at the time of diagnosis was 66.09 years in Asian patients and 59.58 years in European/North American ones.

When focusing on IHC features, we observed a high similarity between the two groups, in terms of TTF1, MUC2, MUC5A5, Villin, Napsin A and SP-A expression. On the other hand, we found a significantly higher rate of CK20-positive tumours in the Asian population (54.1 versus 35.0% of European/North American ones, $P = 0.003$), whereas CK7 and CDX2 were significantly more expressed in PAED samples from Europe and North America, as compared with those reported in Asia ($P = 0.04$ for CK7, $P < 0.0001$for CDX2).

We next sought to determine the molecular differences between the two groups, focusing on the most common gene mutations identified in NSCLC. In particular, we observed a significantly higher rate of EGFR mutations in Asian patients as compared with those from Europe and North America (23.0 versus 1.2%, $P < 0.0001$), whereas an opposite trend was found for KRAS molecular alterations (10.8 versus 60.2% respectively, $P < 0.0001$). In this regard, recent reports on NSCLC described a similar geographical distribution of *EGFR* and *KRAS* mutations, which were also mutually exclusive (Refs 71, 72).

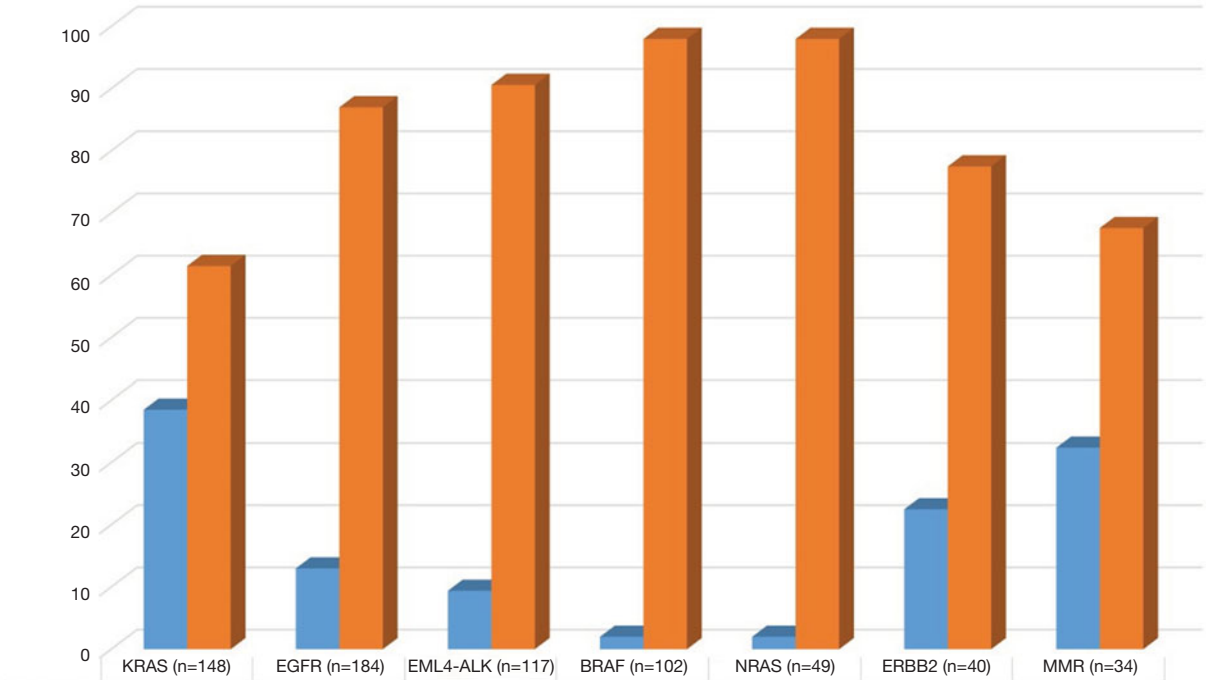
Moreover, no significant differences between the groups were detected with respect to *EML4-ALK* rearrangements, *NRAS* and *BRAF* mutations and MMR deficiency. On the other hand, PAED from Asian countries harboured more *ERBB2* mutations, as compared with those diagnosed in Europe and North America (*ERBB2* mutations: 44.4 versus 4.5%, $P = 0.005$). However, because of the rarity of these molecular alterations in NSCLC (Refs 68, 73, 74), no definitive conclusions can be drawn on their inter-racial variability.

https://doi.org/10.1017/erm.2020.2 Published online by Cambridge University Press



	CK7 (n=236)	TTF-1 (n=237)	CK-20 (n=266)	CDX2 (n=254)	Napsin A (n=143)	MUC2 (n=93)	MUC5A5 (n=23)	Villin (n=128)	CEA (n=31)	SP-A (n=57)	CDH17 (n=14)	SATB2 (n=20)
Positive	81,8%	35,4%	47,0%	80,7%	28,7%	37,4%	47,8%	76,6%	93,5%	42,1%	7,1%	15,0%
Negative	18,2%	64,6%	53,0%	19,3%	71,3%	62,0%	62,4%	23,4%	6,5%	57,9%	92,9%	85,0%

Fig. 2. Graphical representation of the percentages of the positive (light blue bars) and negative (orange bars) immunostaining in PAED patients for the various markers used in all the studies considered analysed in this review. In the lower portion of the graphic, the absolute number of analysed samples and the percentages of positive and negative samples are reported.



	KRAS (n=148)	EGFR (n=184)	EML4-ALK (n=117)	BRAF (n=102)	NRAS (n=49)	ERBB2 (n=40)	MMR (n=34)
Mutated	38,5%	13,0%	9,4%	2,0%	2,0%	22,5%	32,4%
Wild type	61,5%	87,0%	90,6%	98,0%	98,0%	77,5%	67,6%

Fig. 3. Graphical representation of the percentages of the mutated (light blue bars) and wild-type (orange bars) results of the mutational analysis in PAED patients for the various analysed genes in all the studies considered in this review. In the lower portion of the graphic, the absolute number of analysed samples and the percentages of mutated and wild-type samples are reported.

Discussion

Lung adenocarcinoma with enteric differentiation has been long considered a rare clinical-pathological entity, with most reports being anecdotal for decades. However, an increasing interest has been addressed by both pathologists and clinicians towards this NSCLC variant, as proved by the numerous cases described in the last 3 years (Refs 11, 12, 19, 20, 23, 24, 25, 26). At present, there is the lack of consensus about the diagnostic criteria to be employed, making the differential diagnosis between PAED and

https://doi.org/10.1017/erm.2020.2 Published online by Cambridge University Press

Table 2. Distributions of immunostaining and mutational analysis frequencies in PAED patients from the studies considered in this review

	Asian			European + North American			*P* value
No of cases	185			103			–
Sex M/F (%)	91/68 (60.0/40.0)			20/14 (58.8/41.2)			–
Average age	66,09			59,58			0.83
IHC markers	Total number	Positive (%)	Negative (%)	Total number	Positive (%)	Negative (%)	
CK7	129	99 (76.7)	30 (23.3)	100	88 (88.0)	12 (12.0)	0.04
TTF1	130	48 (36.9)	82 (63.1)	100	35 (35.0)	65 (65.0)	0.78
CK20	159	86 (54.1)	73 (45.9)	100	35 (35.0)	65 (65.0)	0.003
CDX2	148	108 (73.0)	40 (27.0)	100	93 (93. 0)	7 (7.0)	0.0001
Napsin A	84	19 (22.6)	65 (77.4)	57	22 (38.6)	35 (61.4)	0.06
Muc2	30	15 (50.0)	15 (50.0)	62	20 (32.3)	42 (67.7)	0.11
MUC5A5	9	2 (22.2)	7 (77.8)	14	9 (64.3)	5 (35.7)	0.09
Villin	72	54 (75.0)	18 (25.0)	55	44 (80.0)	11 (20.0)	0.53
CEA	31	29 (93.5)	2 (6.5)	ND	ND	ND	–
SPA	11	3 (27.3)	8 (72.7)	46	21 (45.7)	25 (54.3)	0.33
Molecular markers	Total number	Mutated (%)	Wild type (%)	Total number	Mutated (%)	Wild type (%)	
KRAS	65	7 (10.8)	58 (89.2)	83	50 (60.2)	33 (39.8)	0.0001
EGFR	100	23 (23.0)	77 (77.0)	83	1 (1.2)	82 (98.8)	0.0001
EML4-ALK	38	4 (10.5)	34 (89.5)	79	7 (8.9)	72 (91.1)	0.75
BRAF	25	2 (8.0)	23 (92.0)	77	0 (0)	77 (100)	0.06
NRAS	18	1 (5.6)	17 (94.4)	31	0 (0)	31 (100)	0.37
ERBB2	18	8 (44.4)	10 (55.6)	22	1 (4.5)	21 (95.5)	0.005
MMR	25	10 (40.0)	15 (60.0)	9	1 (11.1)	8 (88.9)	0.21

MCC often complicated and mainly based on the exclusion of synchronous or metachronous gastrointestinal malignancies (Refs 8, 17, 18, 20, 21, 29, 30).

Indeed, both clinical presentation and radiological features of PAED are almost identical to lung adenocarcinoma (Refs 16, 19), although the main nodule diameter is often higher than 3 cm, differently from other NSCLC histotypes (Ref. 19). Serum CYFRA 21.1 within the normal ranges may help in distinguishing this variant from typical adenocarcinomas, whereas the frequent rising of CEA and CA19.9 may complicate its differentiation from MCC (Refs 19, 20).

IHC features of PAED have been described by several authors, but data are often conflicting and inconclusive (Refs 13, 19, 20, 23, 24, 31, 34). However, scientific societies agree in considering, as major pathological characteristics of PAED, the IHC positivity for at least one marker of colonic differentiation, among CDX2, CK20 and MUC2, as well as the presence of an entero-like tumour cell morphology in more than half sample (Travis 2013, Truini 2015). Interestingly, Matsushima *et al.* showed the lack of *β*-Catenin in PAED samples, compared with the 100% positivity rate of MCCs (Ref. 35); however, the exiguous number of analysed cases does not allow to consider this as an unequivocal criterion for differential diagnosis, for which further investigation is needed.

Molecular characterisation of PAED has been attempted by several authors, who investigated the mutational state of several genes involved in lung and colorectal cancer pathogenesis (Refs 16, 21, 36, 37). Although some discrepancies exist among different reports (Refs 19, 38), we observed a strong correlation between *EGFR* and *KRAS* mutational status and ethnicity, as previously reported for other NSCLC variants (Refs 71, 72). This suggests that, besides the morphological analogy between intestinal malignancies and PAEDs, the latter exhibit a higher degree of molecular similarity to NSCLC, which might influence their clinical management. In agreement with this observation, treatment of PAED with colorectal cancer chemotherapy regimens was not effective (Refs 31, 32), whereas the administration of taxanes, platinum derivatives and gemcitabine resulted in higher response rates (Refs 29, 32).

However, in the 'personalised medicine' era, further clinical investigation is desirable to investigate the potential therapeutic role of targeted therapies and immunotherapy in PAED. In this regard, the identification of *ERBB2* amplification in 44.4% of the Asian patients included in our analysis may pave the way to potential targeted anti-ERBB2 treatments. On the other hand, both the frequent alteration of MMR and the high TMB reported in the literature, as well as the expression of immune checkpoint regulators, may suggest a potential sensitiveness of PAED to immunotherapy (Ref. 33), whose introduction in the clinical practice may significantly improve the outcome of such malignancies.

Supplementary material. The supplementary material for this article can be found at https://doi.org/10.1017/erm.2020.2.

Acknowledgements. This work was supported by the AIRC Associazione Italiana per la Ricerca sul Cancro [grant number 17536] and from the Apulia Region (Oncogenomic Project and Jonico-Salentino Project).

Conflict of interest. All the authors confirm that there are no conflicts of interest.

References

1. **Tsao MS and Fraser RS** (1991) Primary pulmonary adenocarcinoma with enteric differentiation. *Cancer* **68**, 1754–1757.
2. **Weidner N** (1992) Pulmonary adenocarcinoma with intestinal-type differentiation. *Ultrastructural Pathology* **16**, 7–10.
3. **Inamura K *et al.*** (2005) Pulmonary adenocarcinomas with enteric differentiation: histologic and immunohistochemical characteristics compared with metastatic colorectal cancers and usual pulmonary adenocarcinomas. *American Journal of Surgical Pathology* **29**, 660–665.
4. **Yousem SA** (2005) Pulmonary intestinal-type adenocarcinoma does not show enteric differentiation by immunohistochemical study. *Modern Pathology* **18**, 816–821.
5. **Satoh Y *et al.*** (2006) Cytology of pulmonary adenocarcinomas showing enteric differentiation. *Acta Cytologica* **50**, 250–256.
6. **Maeda R *et al.*** (2008) Pulmonary intestinal-type adenocarcinoma. *Interactive Cardiovascular and Thoracic Surgery* **7**, 349–351.
7. **Li HC *et al.*** (2009) Primary pulmonary adenocarcinoma with intestinal differentiation mimicking metastatic colorectal carcinoma: case report and review of literature. *American Journal of Clinical Pathology* **131**, 129–133.
8. **Canney A *et al.*** (2009) Synchronous lung tumours in a patient with metachronous colorectal carcinoma and a germline MSH2 mutation. *Journal of Clinical Pathology* **62**, 471–473.
9. **Wei Q *et al.*** (2010) Expression and significance of TTF-1, CK7, CK5/6, P63 and CK20 in mucin producing lung cancer. *Chinese Journal of Difficult and Complicated Cases* **11**, 822–624.
10. **Tominaga S *et al.*** (2006) A case of intratracheal metastasis of lung adenocarcinoma showing intestinal differentiation. *Haigan* **46**, 173.
11. **Bian T *et al.*** (2017) Combination of cadherin-17 and SATB homeobox 2 serves as potential optimal makers for the differential diagnosis of pulmonary enteric adenocarcinoma and metastatic colorectal adenocarcinoma. *Oncotarget* **8**, 63442–63452.
12. **Nottegar A *et al.*** (2018) Pulmonary adenocarcinoma with enteric differentiation: immunohistochemistry and molecular morphology. *Applied Immunohistochemistry & Molecular Morphology* **26**, 383–387.
13. **Travis WD *et al.*** (2011) International association for the study of lung cancer/American thoracic society/European respiratory society international multidisciplinary classification of lung adenocarcinoma. *Journal of Thoracic Oncology* **6**, 244–285.
14. **Travis WD *et al.*** (2013) Diagnosis of lung adenocarcinoma in resected specimens: implications of the 2011 International Association for the Study of Lung Cancer/American Thoracic Society/European Respiratory Society classification. *Archives of Pathology & Laboratory Medicine* **137**, 685–705.
15. **Truini A *et al.*** (2015) Classification of different patterns of pulmonary adenocarcinomas. *Expert Review of Respiratory Medicine* **9**, 571–586.
16. **Wang CX *et al.*** (2014) Pulmonary enteric adenocarcinoma: a study of the clinicopathologic and molecular status of nine cases. *International Journal of Clinical and Experimental Pathology* **7**, 1266–1274.
17. **El Hammoumi M-M, El Ochi R and and Kabiri EH** (2016) Adenocarcinoma primario de pulmón con morfología entérica asociado a un adenocarcinoma primario de colon. *Archivos de Bronconeumología* **52**, 221.
18. **Travis WD *et al.*** (2015) The 2015 World Health Organization classification of lung tumors: impact of genetic, clinical and radiologic advances since the 2004 classification. *Journal of Thoracic Oncology* **10**, 1243–1260.
19. **Zhao L *et al.*** (2017) Clinicopathological, radiographic, and oncogenic features of primary pulmonary enteric adenocarcinoma in comparison with invasive adenocarcinoma in resection specimens. *Medicine (Baltimore)* **96**, e8153.
20. **Chen M *et al.*** (2018) Distinctive features of immunostaining and mutational load in primary pulmonary enteric adenocarcinoma: implications for differential diagnosis and immunotherapy. *Journal of Translational Medicine* **16**, 81.
21. **Stojsic J *et al.*** (2014) Intestinal type of lung adenocarcinoma in younger adults. *Case Reports in Pulmonology* **2014**, 282196.
22. **Todisco A *et al.*** (2019) Cutaneous metastasis as a primary presentation of a pulmonary enteric adenocarcinoma. *International Journal of Biological Markers* **34**, 421–426.
23. **Lin L *et al.*** (2017) Genetic mutations in lung enteric adenocarcinoma identified using next-generation sequencing. *International Journal of Clinical and Experimental Pathology* **10**, 9583–9590.
24. **Feng C *et al.*** (2018) Clinicopathologic significance of intestinal-type molecules' expression and different EGFR gene status in pulmonary adenocarcinoma. *Applied Immunohistochemistry & Molecular Morphology* **27**, 364–372.
25. **Zhang J *et al.*** (2019) Differential diagnosis of pulmonary enteric adenocarcinoma and metastatic colorectal carcinoma with the assistance of next-generation sequencing and immunohistochemistry. *Journal of Cancer Research and Clinical Oncology* **145**, 269–279.
26. **Jurmeister P *et al.*** (2019) DNA methylation profiling reliably distinguishes pulmonary enteric adenocarcinoma from metastatic colorectal cancer. *Modern Pathology* **32**, 855–865.
27. **Falagas ME *et al.*** (2008) Comparison of PubMed, Scopus, Web of Science, and Google Scholar: strengths and weaknesses. *FASEB Journal* **22**, 338–342.
28. **Kuhn E *et al.*** (2018) Adenocarcinoma classification: patterns and prognosis. *Pathologica* **110**, 5–11.
29. **Handa Y *et al.*** (2016) Pulmonary enteric adenocarcinoma. *General Thoracic and Cardiovascular Surgery* **64**, 749–751.
30. **Garajova I *et al.*** (2015) MicroRNA profiling of primary pulmonary enteric adenocarcinoma in members from the same family reveals some similarities to pancreatic adenocarcinoma-a step towards personalized therapy. *Clinical Epigenetics* **7**, 129.
31. **de Castria TB and de Azevedo Souza MCL** (2016) Pulmonary adenocarcinoma with enteric differentiation: a distinctive histologic subtype. *Journal of Reports and Images in Oncology* **2**, 23–27.
32. **Lin LI *et al.*** (2016) Clinicopathological observation of primary lung enteric adenocarcinoma and its response to chemotherapy: a case report and review of the literature. *Experimental and Therapeutic Medicine* **11**, 201–207.
33. **Jurmeister P *et al.*** (2019) Next generation sequencing of lung adenocarcinoma subtypes with intestinal differentiation reveals distinct molecular signatures associated with histomorphology and therapeutic options. *Lung Cancer (Amsterdam, Netherlands)* **138**, 43–51.
34. **Hatanaka K *et al.*** (2011) Primary pulmonary adenocarcinoma with enteric differentiation resembling metastatic colorectal carcinoma: a report of the second case negative for cytokeratin 7. *Pathology Research and Practice* **207**, 188–191.
35. **Matsushima J *et al.*** (2017) Clinicopathological, immunohistochemical, and mutational analyses of pulmonary enteric adenocarcinoma: usefulness of SATB2 and beta-catenin immunostaining for differentiation from metastatic colorectal carcinoma. *Human Pathology* **64**, 179–185.
36. **Qureshi A and Furrukh M** (2013) Enteric adenocarcinoma lung: a rare presentation in an Omani woman. *BMJ Case Reports* **2013**, 1–3.
37. **Laszlo T *et al.*** (2014) Pulmonary enteric adenocarcinoma indistinguishable morphologically and immunohistologically from metastatic colorectal carcinoma. *Histopathology* **65**, 283–287.
38. **Nottegar A *et al.*** (2017) Pulmonary adenocarcinoma with enteric differentiation: dissecting oncogenic genes alterations with DNA sequencing and FISH analysis. *Experimental and Molecular Pathology* **102**, 276–279.
39. **Planchard D *et al.***. (2018) Metastatic non-small cell lung cancer: ESMO Clinical Practice Guidelines for diagnosis, treatment and follow-up. *Annals of Oncology* **29**(supplement.4), iv192–iv237.
40. **Savonarola A *et al.*** (2012) Pharmacogenetics and pharmacogenomics: role of mutational analysis in anti-cancer targeted therapy. *Pharmacogenomics Journal* **12**, 277–286.
41. **Fujita A *et al.*** (2011) A case of pulmonary adenocarcinoma with enteric differentiation. *Haigan* **51**, 188–192.
42. **Lin D *et al.*** (2013) Pulmonary enteric adenocarcinoma with villin brush border immunoreactivity: a case report and literature review. *Journal of Thoracic Disease* **5**, E17–E20.
43. **Ishida H *et al.*** (2015) [A rare case of lymphangitis carcinomatosa of the lung due to primary pulmonary adenocarcinoma with intestinal differentiation successfully treated with chemotherapy]. *Gan To Kagaku Ryoho* **42**, 371–374.
44. **Metro G *et al.*** (2015) Enteric-type adenocarcinoma of the lung harbouring a novel KRAS Q22 K mutation with concomitant KRAS polysomy: a case report. *Ecancermedicalscience* **9**, 559.
45. **Shina T., *et al.*** (2016) A case of pulmonary enteric adenocarcinoma followed up as metastatic colorectal cancer. *The Journal of the Japanese Association for Chest Surgery* **30**, 696–702.
46. **Fujiwara A, Iwashiro N and Kimura N** (2017) A resected case of pulmonary enteric adenocarcinoma. *Haigan* **57**, 758–762.

https://doi.org/10.1017/erm.2020.2 Published online by Cambridge University Press

47. **Gomez-Hernandez MT *et al.*** (2017) Enteric adenocarcinoma arising from a bronchogenic cyst. *Archivos de Bronconeumologia* **53**, 523–524.
48. **Matsubara D *et al.*** (2017) Inactivating mutations and hypermethylation of the NKX2–1/TTF-1 gene in non-terminal respiratory unit-type lung adenocarcinomas. *Cancer Science* **108**, 1888–1896.
49. **Prakobkit R *et al.*** (2017) Pulmonary adenocarcinoma with enteric differentiation presenting with bronchorrhea. *Journal of Thoracic Oncology* **12**, e120–ee23.
50. **Shomura S *et al.*** (2017) [Surgical case of pulmonary enteric adenocarcinoma]. *Kyobu Geka* **70**, 779–781.
51. **Sun WW *et al.*** (2017) Pulmonary enteric adenocarcinoma with pancreatic metastasis: a case report. *Oncology Letters* **13**, 4651–4656.
52. **Hayama M *et al.*** (2018) A case of primary pulmonary enteric adenocarcinoma mimicking lung metastasis from colorectal cancer. *Journal of the Japan Society for Respiratory Endoscopy* **40**, 584–589.
53. **Miura K and Sakamoto T** (2018) [Pulmonary enteric adenocarcinoma; report of a case]. *Kyobu Geka* **71**, 476–479.
54. **Miyaoka M *et al.*** (2018) CK7/CK20 double-negative pulmonary enteric adenocarcinoma with histopathological evaluation of transformation zone between enteric adenocarcinoma and conventional pulmonary adenocarcinoma. *International Journal of Surgical Pathology* **26**, 464–468.
55. **Suzuki M *et al.*** (2018) Pulmonary adenocarcinoma with high-grade fetal adenocarcinoma component has a poor prognosis, comparable to that of micropapillary adenocarcinoma. *Modern Pathology* **31**, 1404–1417.
56. **Kimura D *et al.*** (2012) A surgical case of lung-intestinal type adenocarcinoma. *Haigan* **52**, 743.
57. **Toyazaki T, Yamamoto Y and Shinji K** (2015) Transverse colon cancer and intestinal lung gland. One case of duplicate cancer. *Haigan* **55**, 558.
58. **Mizoguchi M *et al.*** (2015) A resected case of intestinal lung adenocarcinoma. *Haigan* **55**, 558.
59. **Nojima Y *et al.*** (2015) One resected case of intestinal lung adenocarcinoma. *Haigan* **55**, 558.
60. **Saito K *et al.*** (2015) Intestinal lung adenocarcinoma with relatively long-term follow up. *Haigan* **55**, 624.
61. **Ogihara A *et al.*** (2018) A case of pulmonary enteric adenocarcinoma requiring differentiation from metastatic colorectal cancer. *Haigan* **58**, 55–56.
62. **Lee JG, Kim S and Shim HS** (2012) Napsin A is an independent prognostic factor in surgically resected adenocarcinoma of the lung. *Lung Cancer (Amsterdam, The Netherlands)* **77**, 156–161.
63. **Suzuki M *et al.*** (2015) High-grade fetal adenocarcinoma of the lung is a tumour with a fetal phenotype that shows diverse differentiation, including high-grade neuroendocrine carcinoma: a clinicopathological, immunohistochemical and mutational study of 20 cases. *Histopathology* **67**, 806–816.
64. **Calio A *et al.*** (2017) Increased frequency of bronchiolar histotypes in lung carcinomas associated with idiopathic pulmonary fibrosis. *Histopathology* **71**, 725–735.
65. **Yang L *et al.*** (2016) Detection of ALK translocation in non-small cell lung carcinoma (NSCLC) and its clinicopathological significance using the Ventana immunohistochemical staining method: a single-center large-scale investigation of 1, 504 Chinese Han patients. *Chinese Journal of Cancer Research = Chung-kuo Yen Cheng Yen Chiu* **28**, 495–502.
66. **Yaeger R *et al.*** (2018) Clinical sequencing defines the genomic landscape of metastatic colorectal cancer. *Cancer Cell* **33**, 125–136, e3.
67. **Gao J *et al.*** (2013) Integrative analysis of complex cancer genomics and clinical profiles using the cBioPortal. *Science Signaling* **6**, l1.
68. **Schabath MB, Cress D and Munoz-Antonia T** (2016) Racial and ethnic differences in the epidemiology and genomics of lung cancer. *Cancer Control: Journal of the Moffitt Cancer Center* **23**, 338–346.
69. **Araujo LH and Carbone DP** (2017) Non-small cell lung cancer genomics around the globe: focus on ethnicity. *Journal of Thoracic Disease* **9**, E392–EE94.
70. **Heath EI *et al.*** (2018) Racial disparities in the molecular landscape of cancer. *Anticancer Research* **38**, 2235–2240.
71. **Soh J *et al.*** (2015) Ethnicity affects EGFR and KRAS gene alterations of lung adenocarcinoma. *Oncology Letters* **10**, 1775–1782.
72. **Graham RP *et al.*** (2018) Worldwide frequency of commonly detected EGFR mutations. *Archives of Pathology & Laboratory Medicine* **142**, 163–167.
73. **Dearden S *et al.*** (2013) Mutation incidence and coincidence in non small-cell lung cancer: meta-analyses by ethnicity and histology (mutMap). *Annals of Oncology* **24**, 2371–2376.
74. **Garrido-Castro AC and Felip E** (2013) HER2 driven non-small cell lung cancer (NSCLC): potential therapeutic approaches. *Translational Lung Cancer Research* **2**, 122–127.

https://doi.org/10.1017/erm.2020.2 Published online by Cambridge University Press