Cardiology in the Young

cambridge.org/cty

Congenital heart defects in patients with isolated microtia: evaluation using colour Doppler echocardiographic image

Fengfeng Guo, Lin Lin, Xiaobo Yu, YuPeng Song, Qinghua Yang, LeRen He, Bo Pan and Haiyue Jiang

Department of Auricular Reconstruction, The Plastic Surgery Hospital, Chinese Academy of Medical Sciences (CAMS), Peking Union Medical College, Beijing, China

Original Article

Cite this article: Guo F, Lin L, Yu X, Song YP, Yang Q, He LR, Pan B, and Jiang H (2021) Congenital heart defects in patients with isolated microtia: evaluation using colour Doppler echocardiographic image. *Cardiology in the Young* **31**: 260–263. doi: 10.1017/S104795112000387X

Received: 23 December 2019
Revised: 9 October 2020
Accepted: 14 October 2020
First published online: 17 November 2020

Keywords:
Congenital heart defects; echocardiographic image; isolated microtia; incidence

Author for correspondence: Haiyue Jiang, PhD, Department of Auricular Reconstruction, Plastic Surgery Hospital, Badachu Road 33, Beijing 100144, China. Tel: +86 13911097829. E-mail: baihe090401@126.com

Abstract

Background: The objective of this study was to delineate the characteristics and incidence of congenital heart disease (CHD) in patients with isolated microtia and to determine whether the prevalence of CHD among patients with isolated microtia increases with the severity of microtia. *Methods:* A total of 804 consecutive patients had a pre-operative colour Doppler echocardiographic examination. A retrospective study was performed with the clinical and imaging data from November, 2017 to January, 2019. The χ^2 test was performed to analyse the interaction between isolated microtia and CHD. *Results:* With the colour Doppler echocardiographic examination's data from 804 consecutive isolated microtia patients, we found CHD, including atrial septal defect, ventricular septal defect, tetralogy of Fallot, patent ductus arteriosus, and others, occurred in 52 of 804 patients (6.5%). Atrial septal defect prevalence in patients with isolated microtia was significantly higher than ventricular septal defect (24/804 versus 11/804, $p < 0.05$) and patent ductus arteriosus (24/804 versus 2/804, $p < 0.001$). Ventricular septal defect prevalence in patients with isolated microtia was significantly higher than patent ductus arteriosus (11/804 versus 2/804, $p < 0.05$). All four types of microtia (concha-type microtia, small concha-type microtia, lobule-type microtia, and anotia) had similar incidences of CHD with no difference in the incidences among these types ($p > 0.05$ respectively). Furthermore, there was no significant difference in the incidence of the atrial septal defect among the four subtypes ($p > 0.05$ respectively). Similarly, ventricular septal defect and patent ductus arteriosus also showed no differences ($p > 0.05$ respectively). *Conclusions:* The overall incidences of CHD and three most common CHD subtypes (atrial septal defect, ventricular septal defect, and patent ductus arteriosus) in patients with isolated microtia are higher than general population. The prevalence of CHD among patients with isolated microtia does not increase with the severity of microtia. According to our experience in this study, we suggest colour Doppler echocardiographic imaging should be performed for isolated microtia patients soon after birth if possible. Furthermore, for the plastic surgeon and anaesthesiologist, it is important to take pre-operative colour Doppler echocardiographic images which can help evaluate heart function to ensure the safety of the peri-operative period. Future studies when investigating CHDs associated with isolated microtia could focus on genetic and molecular mechanisms.

Congenital heart disease (CHD), including atrial septal defect, ventricular septal defect, patent ductus arteriosus, tetralogy of Fallot, mitral regurgitation, aortic valvular regurgitation, and so on, occurs in approximately 10–14 of 1000 newborns in recent studies. The incidence varies according to geographic regions, the time of investigation, target population, and case definition.[1–4] It can occur as an isolated congenital anomaly independently, or with a wide variety of non-cardiac anomalies, such as microtia.[5] Microtia, the second most common congenital craniofacial abnormality after oral cleft, is a congenital anomaly of the ear that ranges in severity from mild structural abnormalities to complete absence of the ear and external auditory canal (aural atresia), and it can occur as an isolated birth defect or as part of multiple congenital defects or a syndrome. The incidence of microtia is reported varying from 0.83 to 17.4 per 10,000 births.[6,7] Congenital heart malformations are one of the most common anomalies associated with microtia.[7–9] Few studies have been done encompassing the characteristics and incidence of CHD in patients with isolated microtia (not associated with other craniofacial anomalies or syndromes). The purpose of our study was two-fold. First, we wanted to identify the characteristics and incidence of CHD in patients with isolated microtia and to determine whether the prevalence of CHD among patients with isolated microtia increases with the severity of microtia. Second, we sought to give some guidance to the paediatrician and plastic surgeon with respect to the timely detection and diagnosis of CHD in isolated microtia patients.

© The Author(s), 2020. Published by Cambridge University Press.

Table 1. Characteristics of the patients with isolated microtia

Side			Type of microtia				Sex		Age		
Left	Right	Bilateral	Concha-type microtia	Small Concha-type microtia	Lobule-type microtia	Anotia	Female	Male	Mean	Range	Total
301	461	42	243	92	449	20	213	591			804
37.4	57.3	5.2	30.2	11.4	55.8	2.5	26.5	73.5	91 years	1–31 years	

Methods

Patient selection

A total of 897 patients with microtia underwent individual treatment in the Department of Auricular Reconstruction at the Plastic Surgery Hospital of Peking Union Medical College from November, 2017 to January, 2019. Ninety-three patients with other craniofacial anomalies or syndromes, such as oculo-auriculo-vertebral syndrome, Treacher Collins syndrome, Klippel–Feil syndrome, Townes Brocks, hemifacial microsomia, other chromosomal abnormalities, and so on, were excluded from the study group. Thus, the study included the remaining 804 patients (with a range from 1 year to 31 years, mean age 9.1 years; 762 unilateral, 42 bilateral) with isolated microtia.

Among these patients, 461 cases (57.3%) were right-sided, 301 cases (37.4%) were left-sided, and 42 cases (5.8%) were bilateral. A total of 591 (73.5%) patients were male and 213 (26.5%) were female. According to Nagata's definition,[10–13] 243 cases (30.2%) were grade I (concha-type microtia), 92 cases (11.4%) were grade II (small concha-type microtia), 449 cases (55.8%) were grade III (lobule-type microtia), and 20 cases (2.5%) were grade IV (anotia) (Table 1). The study was approved by the ethics committee of the Plastic Surgery Hospital, Peking Union Medical College, and Chinese Academy of Medical Sciences.

Imaging materials

The colour Doppler echocardiographic image (LOGIQ E9, General Electric Company, Boston, MA, United States of America) was performed pre-operatively for every patient to evaluate cardiovascular anatomy and function. To determine the presence of CHD, three sonographers with more than 8 years of working experience reviewed all images in this double-blind study.

Statistical analysis

Commercially available software (Statistical Package for Social Sciences, version 19.0; SPSS Inc., Chicago, IL, United States of America) was used for the statistical analysis. The χ^2 test was used to determine the relationship between isolated microtia and CHD. A p value of <0.05 was considered statistically significant.

Results

We observed 846 ears in 804 patients according to Nagata's definition and classified into four types (concha-type microtia, small concha-type microtia, lobule-type microtia, and anotia) (Fig 1). A retrospective study was performed with the imaging data from 804 consecutive patients that received a pre-operative colour Doppler echocardiographic imaging.

Overall, CHD, including atrial septal defect, ventricular septal defect, patent ductus arteriosus, and others, occurred in 52 of 804 patients (6.5%). Nine of 804 patients (1.1%) had two or more kinds of cardiac malformation. The incidences of the atrial septal defect, ventricular septal defect, patent ductus arteriosus, and other kinds of cardiac malformations were 3.0% (24/804), 1.4% (11/804), 0.2% (2/804), and 3.1% (25/804), respectively. We found atrial septal defect prevalence in patients with isolated microtia was significantly higher than ventricular septal defect ($p < 0.05$) and patent ductus arteriosus ($p < 0.001$). Ventricular septal defect prevalence in patients with isolated microtia was significantly higher than patent ductus arteriosus ($p < 0.05$).

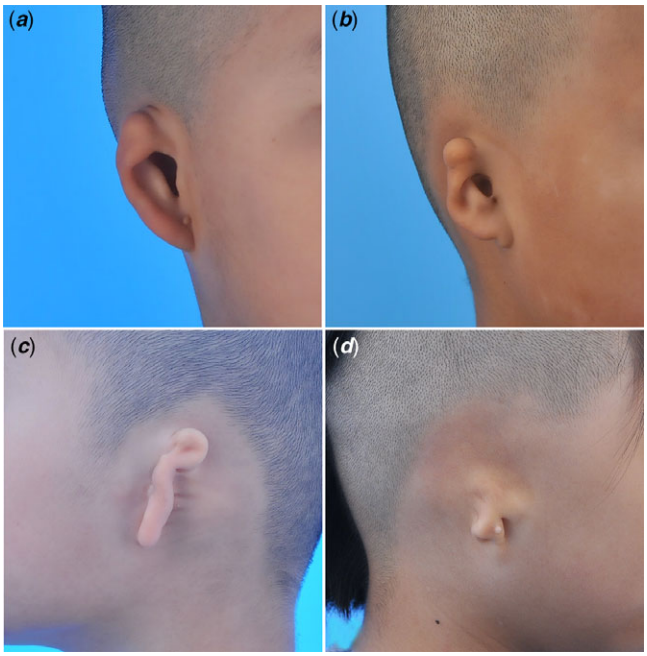


Figure 1. Patients with isolated microtia varying from type I to type IV. (***a***) Type I, concha-type microtia, with the remnant ear, ear lobule, concha, acoustic meatus, tragus, and incisura intertragica. (***b***) Type II, small concha-type microtia, showing the remnant ear and lobule and a small indentation representing the concha. (***c***) Type III, lobule-type microtia, with the remnant ear and ear lobule and without the concha, acoustic meatus, and tragus. (***d***) Type IV, anotia with complete or almost complete absence of the external ear.

The incidences of the CHD in concha-type microtia, small concha-type microtia, lobule-type microtia, and anotia patients were 6.6% (16/243), 4.3% (4/92), 6.9% (31/449), and 5.0% (1/20), respectively. All four types of isolated microtia had similar incidences of CHD and we found no differences in the incidences among these subtypes ($p > 0.05$). The incidences of the atrial septal defect, ventricular septal defect, patent ductus arteriosus, and other kinds of cardiac malformations with respect to the subtypes of microtia were, respectively, 3.3% (8/423), 1.2% (3/423), 0.4% (1/423), and 3.3% (8/423)in concha-type microtia; 1.1% (1/92), 1.1% (1/92), 0% (0/92), and 2.2% (2/92) in small concha-type microtia; 3.3% (15/449),

https://doi.org/10.1017/S104795112000387X Published online by Cambridge University Press

Table 2. Incidents of CHD in patients with isolated microtia

	Concha-type microtia	Small Concha-type microtia	Lobule-type microtia	Anotia	All types
Patients	243	92	449	20	804
Atrial septal defect	8 (3.3%)	1 (1.1%)	15 (3.3%)	0 (0.0%)	24 (3.0%)
Ventricular septal defect	3 (1.2%)	1 (1.1%)	7 (1.6%)	0 (0.0%)	11 (1.4%)
Patent ductus arteriosus	10 (0.4%)	0 (0.0%)	1 (0.2%)	0 (0.0%)	2 (0.2%)
Others	8 (3.3%)	2 (2.2%)	13 (2.9%)	2 (10.0%)	25 (3.1%)
Total patients	16 (6.6%)	4 (4.3%)	31 (6.9%)	1 (5.0%)	52 (6.5%)

1.6% (7/449), 0.2% (1/449), and 2.9% (13/449) in lobule-type microtia; and 0% (0/20), 0% (0/20), 10.0% (2/20), and 5.0% (1/20) in anotia patients (Table 2). Furthermore, this retrospective study found no significant differences in the incidence of the atrial septal defect, ventricular septal defect, or patent ductus arteriosus among the four subtypes ($p > 0.05$ for all comparisons).

Discussion

In China, the total prevalence of microtia is 3.06 per 10,000 births (1933 cases with anotia/microtia were identified among 6,308,594 individuals), and the prevalence of isolated microtia is 2.25 per 10,000 births.[14] CHD is the most common type of congenital malformation and contributes significantly to infant mortality and morbidity.[1,15–17] It occurs in approximately 10–14 of 1000 newborns in recent studies.[1–4] Birth prevalence of the three most common subtypes of CHD reported among worldwide (per 1000 live births) was: atrial septal defect, 1.64; ventricular septal defect, 2.62; and patent ductus arteriosus, 0.87.[18] Microtia, the second most common congenital craniofacial abnormality after oral cleft, is a congenital anomaly of the ear that can be easily diagnosed by simple physical examination and inspection immediately after birth, so misdiagnosis is rare. It can occur as an isolated birth defect or as a part of multiple congenital defects or a syndrome. CHD is one of the most common anomalies associated with microtia.[7–9] As microtia may be associated with syndromes, careful general physical examination, sometimes with a multi-slice spiral computerised tomography (CT) scan with three-dimensional reconstruction, and colour Doppler ultrasonography would be done, so CHD and other associated deformities can be found and treated at the appropriate time. Of note for isolated microtia, CHD might not be found immediately after birth. Pre-operative examination is therefore required to diagnose CHD which may have serious implications in microtia patients who require surgical repair under general anaesthesia. However, there are very few studies about CHD in patients with isolated microtia. Thus, this retrospective study reports for the first time on the characteristics and incidence of congenital heart defects in patients with isolated microtia.

In our study, all the data were acquired from the Department of Auricular Reconstruction at the Plastic Surgery Hospital of Peking Union Medical College. The patients in this study were relatively young and all were Chinese. Isolated microtia patients or microtia patients associated with other craniofacial anomalies or syndromes were all diagnosed mainly based on clinical features and medical history. In agreement with previous studies about microtia,[2,3,7–9] we found the overall incidences of CHD in patient with isolated microtia (52/804, 6.5%) and the three most common CHD subtypes (atrial septal defect, 3.0% (24/804); ventricular septal defect, 1.4% (11/804); and patent ductus arteriosus, 0.2% (2/804)) were also significantly higher than the general population. While, the overall incidence is lower than that reported in the previous study (70/672, 10.6%) from our department,[19] the main reason might be that patient selection criteria are different and both studies are hospital-based rather than population-based, as well as the being over different time periods. It is also lower than the study reported by Ramprasad et al,[20] which indicated that 40.4% (19/47) of their microtia patients had CHD. The reason for this difference might be that subjects in their study included isolated microtia and those associated with other craniofacial anomalies or syndromes. In addition, the sample size (47) was small, and may not be representative.

In addition, our e study demonstrates that all four subtypes of microtia show no difference in the incidences of CHD overall, or in the three most common CHD subtypes (atrial septal defect, ventricular septal defect, and patent ductus arteriosus). That is to say, the mildest type microtia (concha-type microtia) through to the severest type microtia (anotia), all have the same risk of having CHD or these specific types of CHD. Children with microtia are usually treated with total ear reconstruction surgery under general anaesthesia, thus, for the plastic surgeon and anaesthesiologist, it is important to undertake pre-operative colour Doppler echocardiography to evaluate heart anatomy and function to ensure the safety of peri-operative period and help avoid complications of the cardiovascular system. Furthermore, it is important that obstetricians, paediatricians and plastic surgeons are aware of this association when meeting patients with isolated microtia in outpatients. We suggest that patients with any type of isolated microtia should if possible have a complete echocardiographic study soon after birth with the consent of their parents.

Our study showed that CHD occurred in a significantly greater proportion of patients with isolated microtia than the general population. The exact cause of these differences is unclear, but the disturbance of neural crest cells and vascular disruption are presumed to be involved.[21,22] So, further exploration is needed. From a developmental point of view, it is difficult to explain the co-occurrence of various congenital abnormalities because of the formation of different structures at different points during development. Therefore, it is necessary to investigate pathogenic mutations, along with potential causative genetic and molecular mechanisms of the specific phenotype with next-generation genome sequencing techniques and gene function analysis. In our clinical centre, gene testing was successively done in eligible isolated microtia patients with CHD to investigate the pathogenetic mechanism involved. The complexity and high incidence of CHD associated with isolated microtia should also prompt clinicians treating such children to take into account other malformations so as to improve diagnosis and treatment.

https://doi.org/10.1017/S104795112000387X Published online by Cambridge University Press

Conclusions

Our study has demonstrated the characteristics and incidence of CHD and the three most common CHD subtypes in patients with isolated microtia. Overall incidences of CHD in patient with isolated microtia are significantly higher than the general population. The prevalence of CHD among patients with isolated microtia does not increase with the severity of microtia. According to our experience and this study, we suggest that colour Doppler echocardiography be performed for isolated microtia patients immediately after birth if possible. Furthermore, for plastic surgeons and anaesthesiologists, it is important to have an echocardiographic study to evaluate heart function to ensure the safety of the peri-operative period. Future studies investigating CHDs associated with isolated microtia could focus on genetic and molecular mechanisms.

Acknowledgements. H.J., Q.Y., and F.G. conceptualised and designed the paper; B.P., L.H., L.L., J.Z., and F.G. carried out the data collection, reviewed and revised the manuscript, and approved the final manuscript as submitted. All the authors approved the final manuscript as submitted and agree to be accountable for all aspects of the work. We thank all the patients for their participation and permission in this study.

Financial support. This study was supported by the CAMS Innovation Fund for Medical Sciences (CAMS-2017-I2M-1-007).

Conflicts of interest. None.

References

1. Hoffman JI, Kaplan S. The incidence of congenital heart disease. J Am Coll Cardiol 2002; 39: 1890–1900.
2. Marelli AJ, Mackie AS, Ionescu-Ittu R, Rahme E, Pilote L. Congenital heart disease in the general population: changing prevalence and age distribution. Circulation 2007; 115: 163–172.
3. Yeh SJ, Chen HC, Lu CW, et al. Prevalence, mortality, and the disease burden of pediatric congenital heart disease in Taiwan. Pediatr Neonatol 2013; 54: 113–118.
4. Egbe A, Uppu S, Stroustrup A, Lee S, Ho D, Srivastava S. Incidences and sociodemographics of specific congenital heart diseases in the United States of America: an evaluation of hospital discharge diagnoses. Pediatr Cardiol 2014; 35: 975–982.
5. Calzolari E, Barisic I, Loane M, et al. Epidemiology of multiple congenital anomalies in Europe: a EUROCAT population-based registry study. Birth Defects Res A Clin Mol Teratol 2014; 100: 270–276.
6. Castilla EE, Orioli IM. Prevalence rates of microtia in South America. Int J Epidemiol 1986; 15: 364–368.
7. Harris J, Källén B, Robert E. The epidemiology of anotia and microtia. J Med Genet 1996; 33: 809–813.
8. Kaye CI, Rollnick BR, Hauck WW, et al. Microtia and associated anomalies: statistical analysis. Am J Med Genet 1989; 34: 574–578.
9. Mastroiacovo P, Corchia C, Botto LD, et al. Epidemiology and genetics of microtia-anotia: a registry-based study on over one million births. J Med Genet 1995; 32: 453–457.
10. Nagata S. A new method of total reconstruction of the auricle for microtia. Plast Reconstr Surg 1993; 92: 187–201.
11. Nagata S. Modication of the stages in total reconstruction of the auricle: Part I. Grafting the three-dimensional costal cartilage framework for lobule-type microtia. Plast Reconstr Surg 1994; 93: 221–230.
12. Nagata S. Modication of the stages in total reconstruction of the auricle: part II. Grafting the three-dimensional costal cartilage framework for concha-type microtia. Plast Reconstr Surg 1994; 93: 231–242.
13. Nagata S. Modication of the stages in total reconstruction of the auricle: part III. Grafting the three-dimensional costal cartilage framework for small concha-type microtia. Plast Reconstr Surg 1994; 93: 243–253
14. Deng K, Dai L, Yi L, et al. Epidemiologic characteristics and time trend in the prevalence of anotia and microtia in China. Birth Defects Res A Clin Mol Teratol 2016; 106: 88–94.
15. Bernier PL, Stefanescu A, Samoukovic G, et al. The challenge of congenital heart disease worldwide: epidemiologic and demographic facts. Semin Thorac Cardiovasc Surg Pediatr Card Surg Annu 2010; 13: 26–34.
16. Parker SE, Mai CT, Canfield MA, et al. National birth defects prevention network. upatent ductus arteriosusted national birth prevalence estimates for selected birth defects in the United States, 2004–2006. Birth Defects Res A Clin Mol Teratol 2010; 88: 1008–1016.
17. Lee K, Khoshnood B, Chen L, et al. Infant mortality from congenital malformations in the United States, 1970–1997. Obstet Gynecol 2001; 98: 620–627.
18. van der Linde D, Konings EE, Slager MA, et al. Birth prevalence of congenital heart disease worldwide: a systematic review and meta-analysis. J Am Coll Cardiol 2011; 58: 2241–2247.
19. Zhang Y, Jiang H, Yang Q, et al. Microtia in a Chinese specialty clinic population: clinical heterogeneity and associated congenital anomalies. Plast Reconstr Surg 2018; 142: 892–903.
20. Ramprasad VH, Shaffer AD, Jabbour N. Utilization of diagnostic testing for renal anomalies and congenital heart disease in patients with microtia. Otolaryngol Head Neck Surg 2020; 21: 554–558.
21. Bartel-Friedrich S. Congenital auricular malformations: description of anomalies and syndromes. Facial Plast Surg 2015; 31: 567–580.
22. Sadler TW, Rasmussen SA. Examining the evidence for vascular pathogenesis of selected birth defects. Am J Med Genet A 2010; 152: 2426–2436.

https://doi.org/10.1017/S104795112000387X Published online by Cambridge University Press