The Journal of Laryngology & Otology

cambridge.org/jlo

How we do it: impacted oesophageal foreign body removal using a dilatation balloon

P D Chakravarty[1], T Kunanandam[2] and G Walker[1]

[1]Departments of Paediatric Surgery, Glasgow, Scotland, UK and [2]Otolaryngology – Head and Neck Surgery, Royal Hospital for Children, Glasgow, Scotland, UK

Abstract

Background. Ingested foreign bodies are a common presentation to paediatric ENT services. Depending on the site, these are usually managed with flexible or rigid oesophagoscopy and retrieval. This paper presents a novel technique for removing a hollow foreign body that could not be removed using conventional means.

Method and results. After rigid and flexible approaches failed, a guidewire was passed through the foreign body under fluoroscopic guidance and a dilatation balloon passed through the lumen of the object. Inflating the balloon allowed dilatation of the inflamed mucosa above and below the object, facilitating straightforward removal under traction.

Conclusion. This is a novel and reproducible technique that uses equipment readily available in tertiary referral centres. Employed in this context, the technique enabled removal of an impacted object surrounded by granulation tissue, and would be appropriate for other objects with a lumen.

Short Communication

Mr P D Chakravarty takes responsibility for the integrity of the content of the paper

Cite this article: Chakravarty PD, Kunanandam T, Walker G. How we do it: impacted oesophageal foreign body removal using a dilatation balloon. *J Laryngol Otol* 2021;**135**:746–748. https://doi.org/10.1017/S002221512100178X

Accepted: 27 December 2020
First published online: 16 July 2021

Key words:
Esophagus; Dilatation; Granuloma, Foreign Body

Author for correspondence:
Mr Patrick Daragh Chakravarty, Department of Otolaryngology – Head and Neck Surgery, Queen Elizabeth University Hospital, Glasgow G51 4TF, Scotland, UK
E-mail: Daragh.chakravarty@ggc.scot.nhs.uk

Introduction

Foreign body ingestion amongst children is a common presentation to the emergency department. It requires prompt recognition and management to prevent potentially life-threatening complications, including oesophageal perforation, mediastinitis and tracheoesophageal fistula formation.[1]

The narrowest point of the oesophagus is at the level of the cricopharyngeus muscle, and as a result this is the most common site for foreign body impaction.[2] Depending on the nature of the foreign body and the skills of the attending medical teams, a range of approaches can be employed for removal of upper oesophageal foreign bodies. Flexible upper gastrointestinal endoscopy can be undertaken with a host of retrieval devices (e.g. grasping forceps, snares baskets), but alternatives include rigid oesophagoscopy or balloon extraction under fluoroscopic guidance. Hollow foreign bodies present a unique challenge, as they can be difficult to visualise and grasp if the lumen is large, and difficult to deliver past oesophageal sphincters or the adjacent inflammation or granulation tissue.

It is current practice at our centre to undertake rigid oesophagoscopy in the first instance for suspected upper oesophageal foreign body impaction. We present a novel technique using oesophageal balloon dilatation with fluoroscopic guidance, which we propose can be employed following unsuccessful rigid and flexible oesophagoscopy with the usual retrieval devices.

Technical description

A 13-month-old child presented with an oesophageal foreign body. Under general anaesthetic, with an endotracheal tube in situ, the upper margin of a metallic, cylindrical foreign body (Figure 1) could be only partially visualised with a rigid oesophagoscope. The upper rim of the object was covered in granulation tissue. Direct removal was deemed too risky as the condition of the surrounding tissues could not be determined.

An XP260 paediatric flexible gastroscope (Olympus, Tokyo, Japan) was passed into the oesophagus. Under visualisation, it was possible to pass a 0.035-inch (0.889 mm) guide wire (Terumo, Leuven, Belgium) between the foreign body and the oesophageal wall, into the stomach. Attempts to pass a nasogastric tube over this guide wire were unsuccessful, as the foreign body was tightly impacted against the oesophageal wall.

Under fluoroscopic guidance, a second guide wire was passed through the lumen of the object (Figure 2a), and an oesophageal dilatation balloon (Wanda, 12 mm × 40 mm × 80 cm; Boston Scientific, Marlborough, Massachusetts, USA) was passed over the guide wire, with radio-opaque markers used to approximate position. The balloon was inflated to 4 bar pressure (Figure 2b). With gentle traction, the foreign body was removed safely, along with the balloon, under fluoroscopic screening (Figure 2c). A nasogastric tube was advanced over the original guide wire and secured in place for post-operative enteral feeding.

© The Author(s), 2021. Published by Cambridge University Press

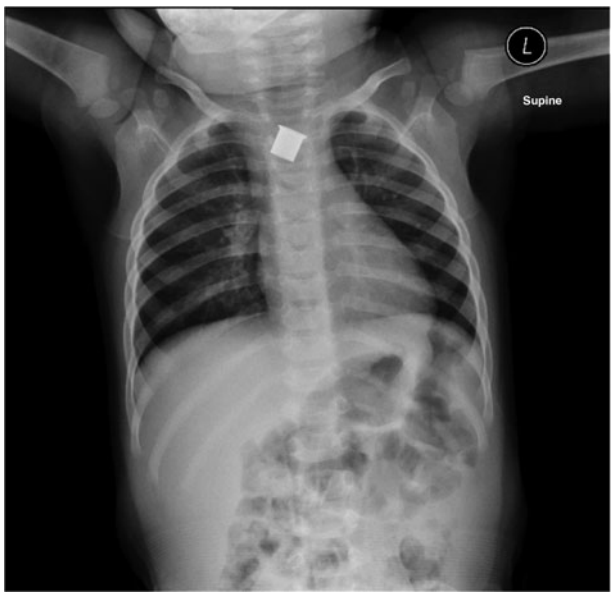


Fig. 1. Plain anteroposterior radiograph showing position of the foreign body. L = left

radiolucent objects are often missed on plain radiographs. We present a reproducible method for retrieving foreign bodies associated with significant inflammation and granulation, using equipment readily available in most tertiary paediatric hospital operating theatres. Expertise in operating under fluoroscopy is required, and the involvement of interventional radiology or paediatric surgery staff may be needed for this technique. The Foley catheter technique was not felt appropriate in this case given the overlapping granulation tissue proximal to the foreign body. The use of an oesophageal dilatation balloon, with the help of a guide wire, enabled dilatation of the oesophageal lumen proximal and distal to the impacted object, thereby potentially increasing the efficacy of the extraction.[6]

Although there are no published studies or reports discussing the retrieval of hollow foreign bodies from the oesophagus, Munoz and colleagues[7] described a small case series of hollow objects successfully removed from the stomach using an anchoring oesophageal dilatation balloon: this was used to mount the object onto a flexible endoscope, with subsequent removal without fluoroscopic guidance.

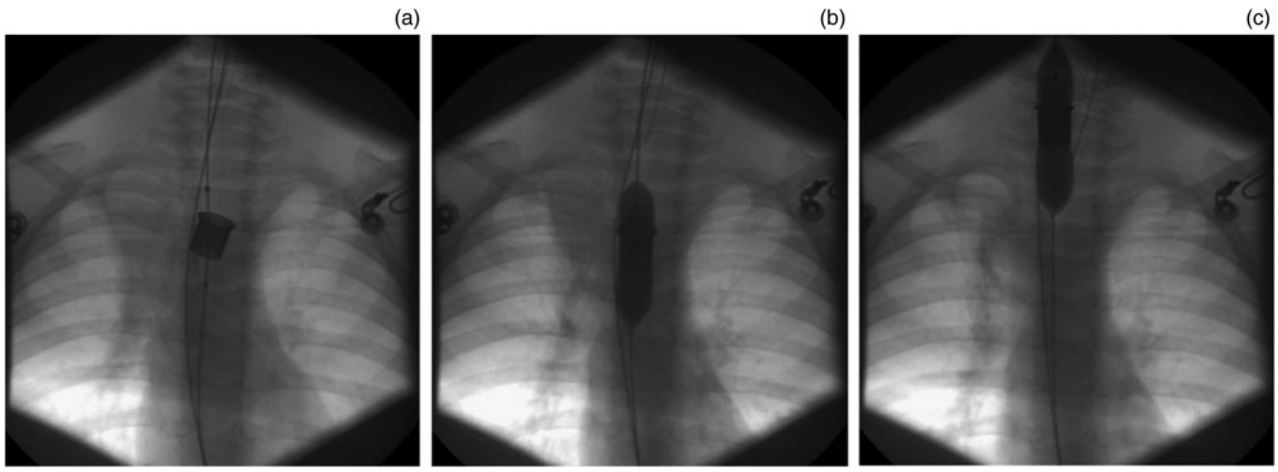


Fig. 2. (a–c) Fluoroscopy images showing oesophageal dilatation balloon extraction.

Discussion

Flexible and rigid oesophagoscopy are successful in retrieving upper oesophageal foreign bodies in the vast majority of instances on the first attempt.[3] The most commonly retrieved items in the paediatric population are coins and food boluses, although the prevalence of button battery ingestion is increasing.[4] Tissue necrosis and formation of granulation tissue can complicate button battery ingestion, making extraction challenging, similar to the case described. Conventional methods can usually be employed, even with unusual foreign bodies, but there is a paucity of literature addressing those that cannot be adequately visualised directly or endoscopically.

For many years, Foley catheter balloon inflation under fluoroscopic guidance had been employed as a less invasive means of removing upper oesophageal foreign bodies. However, it has largely been superseded by oesophagoscopy because of: the inability to examine surrounding mucosa, the possibility of missing radiolucent objects and a high failure rate.[5]

Creative solutions are required intra-operatively during foreign body extraction, as soft tissue abnormalities and

Conclusion

While the majority of impacted objects (e.g. coins and food boluses) can be definitively managed in the first instance with a low incidence of complications, hollow oesophageal foreign bodies present a unique challenge, with no published literature to inform surgeons. We report a novel technique for removing impacted objects using an oesophageal dilatation balloon under fluoroscopic guidance that may avoid the need for an open procedure.

Competing interests. None declared

References

1 Gregori D, Scarinzi C, Morra B, Salerni L, Berchialla P, Snidero S *et al.* Ingested foreign bodies causing complications and requiring hospitalization in European children: results from the ESFBI study. *Pediatr Int* 2010;**52**:26–32

2 Stack LB, Munter DW. Foreign bodies in the gastrointestinal tract. *Emerg Med Clin North Am* 1996;**14**:493–521

https://doi.org/10.1017/S002221512100178X Published online by Cambridge University Press

3 Russell R, Lucas A, Johnson J, Yannam G, Griffin R, Beierle E *et al*. Extraction of esophageal foreign bodies in children: rigid versus flexible endoscopy. *Pediatr Surg Int* 2014;**30**:417–22
4 Haddad N, Wilson JD, Fard D, Levi JR. Pediatric button battery ingestion: publication trends in the literature. *Am J Otolaryngol* 2020;**41**:102401
5 Hawkins DB. Removal of blunt foreign bodies from the esophagus. *Ann Otol Rhinol Laryngol* 1990;**99**:935–40
6 Towbin R, Lederman HM, Dunbar JS, Ball WS, Strife JL. Esophageal edema as a predictor of unsuccessful balloon extraction of esophageal foreign body. *Pediatr Radiol* 1989;**19**:359–60
7 Munoz JC, Habashi MD, Corregidor AM, Bass R, Alizadeh M, Gupta R *et al*. Extraction of hollow gastric foreign bodies by flexible upper endoscopy assisted by a through-the-scope balloon catheter for anchoring. *Gastrointest Endosc* 2008;**67**:519–21

https://doi.org/10.1017/S002221512100178X Published online by Cambridge University Press