The Journal of Laryngology & Otology

cambridge.org/jlo

Petrous apex pneumatisation in children: a radiological study

T Hardcastle[1], I McKay-Davies[2] and M Neeff[1]

[1]Department of ORL, Auckland City Hospital, New Zealand and [2]ENT Department, Maidstone and Tunbridge Wells NHS Trust, UK

Abstract

Objective. This study aimed to investigate petrous apex pneumatisation in children, as an understanding of petrous apex pneumatisation is useful in the diagnosis and surgical management of middle-ear disease.

Methods. Computed tomography head scans from 1700 patients aged 0–16 years were assessed. Petrous apex bone and air cell volumes were calculated to determine the degree of petrous apex pneumatisation. Scans were analysed for communicating tracts between the middle ear and petrous apex.

Results. Petrous apex pneumatisation was found in 21.0 per cent of patients. Positive relationships were found between age and petrous apex pneumatisation prevalence ($r_s = 0.990$, $p < 0.001$), and between age and degree of petrous apex pneumatisation ($r_s = 0.319$, $p < 0.001$). Petrous apex pneumatisation prevalence did not significantly differ by sex or ethnicity. Communicating tracts were identified in 84.3 per cent of patients with petrous apex pneumatisation, most commonly anterior to the otic capsule.

Conclusion. In children, the prevalence and degree of petrous apex pneumatisation increases with age, but prevalence is not affected by sex or ethnicity.

Main Article

Dr T Hardcastle takes responsibility for the integrity of the content of the paper

Cite this article: Hardcastle T, McKay-Davies I, Neeff M. Petrous apex pneumatisation in children: a radiological study. *J Laryngol Otol* 2020;**134**:798–803. https://doi.org/10.1017/S0022215120001681

Accepted: 26 May 2020
First published online: 24 August 2020

Key words:
Petrous Bone; Tomography, X-Ray Computed; Pediatrics; Anatomy

Author for correspondence:
Dr Tim Hardcastle,
Department of Otorhinolaryngology, Head and Neck Surgery, Auckland City Hospital, 2 Park Road, Auckland 1023, New Zealand
E-mail: thar956@aucklanduni.ac.nz
Fax: +64 9 377 9656

Introduction

The petrous apex is the pyramidal-shaped medial projection of the petrous temporal bone. The apex sits within the angular interval produced by the greater wing of the sphenoid and the basilar part of the occipital bone forming part of the skull base. Anterolaterally to the petrous apex are the carotid canal, tensor tympani muscle and Eustachian tube. Posteriorly lies the internal auditory meatus and occipital bone with which it forms the jugular foramen. Superiorly within the apex is Meckel's cave, a depression for the trigeminal ganglion. Medial to the apex sits the clivus, and laterally the otic capsule. The petrous apex is made up of dense bone, bone marrow and, in those patients with pneumatisation, epithelium-lined air cells.

Pneumatisation is the development of air-filled spaces within bone due to epithelial infiltration during development,[1,2] resulting in aerated spaces lined with mucus-secreting epithelia.[1,3,4] The pneumatisation of the temporal bone is initiated at 22–24 weeks' gestation, beginning with the mastoid antrum.[5,6] Aeration of the mastoid and remainder of the temporal bone continues after birth and ceases around puberty.[4–7] Temporal bone pneumatisation is thought to arise primarily from positive pressures produced by the nasopharynx, transmitted through ventilation via the Eustachian tube.[2,4] Thus, the degree of temporal bone pneumatisation is suggested to be due to the degree of Eustachian tube ventilation.[8] Pneumatisation is further contributed to by the extension of pneumatised mastoid antrum and mastoid air cells to the apex through multiple tracts around the otic capsule.[9–11] These tracts have been described as supralabyrinthine, infralabyrinthine, posteromedial, anterior and along the arcuate artery.[9]

Aside from the mastoid process, pneumatisation of the temporal bone varies substantially between individuals.[3,9,12,13] In adults, aeration of the petrous apex is present in 11–40 per cent of the population and is regarded as a normal anatomical variant.[9,14–16] The degree of pneumatisation varies between people, and, in the pneumatised petrous apices, 4–7 per cent are asymmetrical.[3,17,18]

The air tracts from the mastoid air cells into the petrous apex can provide pathways for infection and other disease in both children and adults.[3,10,19] Effusions in the petrous apex air cells can be idiopathic or occur in diseases like otitis media.[18,20] Despite resolution of the middle-ear disease, effusions can persist because of adhesive fibrosis of the communicating air tracts between the apex and middle ear.[10,19,20] Rarely, otomastoiditis can develop into apical petrositis (overt suppurative infection of the pneumatised petrous apex). Apical petrositis has the potential to cause osteomyelitis of the skull base and adjacent structures such as the meninges and cavernous sinus, which, although rare, can be fatal.[21] In addition, lesions such as cholesteatoma and cholesterol granuloma can occur in apex air cells.[10,17–19] The presence of pneumatisation also has operative implications during procedures such as subtotal petrosectomy with blind sac closure, in which

© The Author(s), 2020. Published by Cambridge University Press

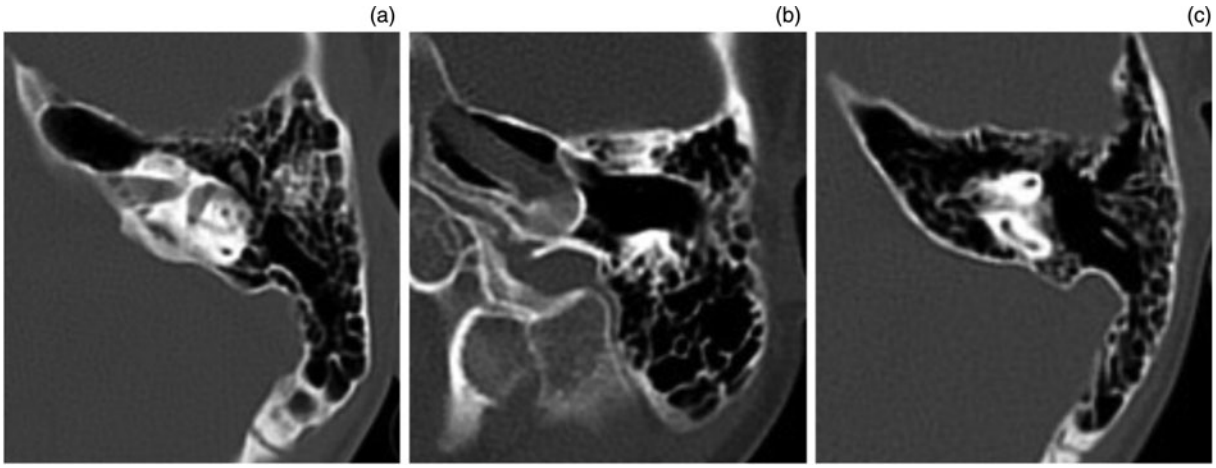


Fig. 1. Examples of petrous apex pneumatisation. (a) Petrous apex pneumatisation in the plane of the incudomalleolar joint, with communication with the mastoid antrum anterior to the otic capsule, in a 15-year-old patient. (b) Petrous apex pneumatisation in the inferior petrous apex at the level of the carotid artery in a five-year-old patient. (c) Petrous apex pneumatisation in the superior petrous apex, with superior and posterior semicircular canals visible, and communication with the mastoid air cell system, in a 10-year-old patient.

mucosa-lined air cells are obliterated to treat disorders including recalcitrant otitis media.[22]

In summary, petrous apex pneumatisation is a normal anatomical variant, but has potentially significant implications for otological pathology and surgery. Although other aspects of the temporal bone have been widely studied, such as the volume of mastoid air cells, there has been minimal research investigating pneumatisation of the petrous apex, particularly using computed tomography (CT). This study aimed to investigate and quantify petrous apex pneumatisation in the paediatric population.

Materials and methods

Ethical approval was obtained from The Health and Disability Ethics Commission of New Zealand (approval code: 17/NTA/266), with institutional ethical approval from the Auckland District Health Board (approval code: A+7916).

Contrast-enhanced and non-contrast CT head scans of 1700 paediatric patients (aged 16 years or under) performed between May 2010 and December 2017 were acquired from Auckland City Hospital records. The axial and coronal CT scans were taken in 4 mm thick, contiguous, non-overlapping sections, and scanned using a 128-slice dual-source Somatom Plus 4 scanner (Siemens, Erlangen, Germany) as per Auckland City Hospital radiological protocols.[23] Scans were taken from below the foramen magnum to the vertex of the skull. The most recent 100 scans from each 0–16 year group (0–1 years, 1–2 years, 2–3 years and so on) that met the inclusion criteria were reviewed by a single observer (TH) to assess for petrous apex pneumatisation.

In this population, reasons for the scans included trauma or intracranial assessment, and management of malignant, infectious, inflammatory or psychiatric diseases. Scans were excluded if they showed temporal bone trauma specifically or middle-ear disease, or if there was a record of this in their medical history based on diagnostic codes. Patients were also excluded if scans were 'duplicate' i.e. an individual patient had more than one scan. All patient scans were anonymised prior to image analysis.

The axial CT scans were analysed for prevalence of petrous apex pneumatisation in terms of: each year of age, whether petrous apex pneumatisation was unilateral or bilateral, and degree of petrous temporal bone pneumatisation (as a percentage volume). Sub-analysis based on gender and ethnicity was also carried out. Finally, the scans were assessed to examine communicating tracts between the petrous apex cells and the rest of the temporal bone.

Three slices were examined per patient scan: a slice at the level of the incudomalleolar joint, a slice above and a slice below (Figure 1). The incudomalleolar joint is easily identifiable and has been used in a previous study assessing pneumatisation in other parts of the temporal bone.[24] In patients with bilateral pneumatisation, both sides were analysed. Computed tomography scan image analysis was carried out using ImageJ® Fiji® software.[25] Techniques used to analyse air cell volume are similar to those previously described in mastoid pneumatisation.[24,26]

For each axial CT scan slice, the petrous apex was identified and, using a standardised identification method, isolated from the rest of the image using a cropping tool. Each image was converted to 8 bit. To isolate the aerated air spaces within the bone, the upper colour threshold levels of the image were altered between 65 and 115 (Figure 2). The area of air cells in each slice was measured using the 'Measure' tool in ImageJ software. The three slices of each scan were then used to calculate the volume of the air cells by multiplying the sum of the areas of each slice (in square centimetres) by the thickness of the slices (0.4 cm). The volume of the petrous apex bone was also calculated using this method, or manually traced around if threshold levels were not able to isolate the bone itself. The percentage of petrous apex pneumatisation in each patient was calculated by comparing the air cell volume with the total petrous apex bone volume.

Statistical analysis was carried out using SPSS software, version 25.0 (IBM, Armonk, New York, USA). The Spearman rank-order correlation test was employed to assess the strength of correlation between the prevalence of petrous apex pneumatisation and age. Chi-square tests were used to compare the prevalence of petrous apex pneumatisation between genders and ethnicities. Further Spearman rank-order correlations were used to determine the relationship between petrous apex pneumatisation volume relative to the petrous temporal bone and age, and for comparing volumes between genders.

Results

Overall prevalence

Of the 1700 scans studied, the prevalence of petrous apex pneumatisation in the study population was 21.0 per cent

https://doi.org/10.1017/S0022215120001681 Published online by Cambridge University Press

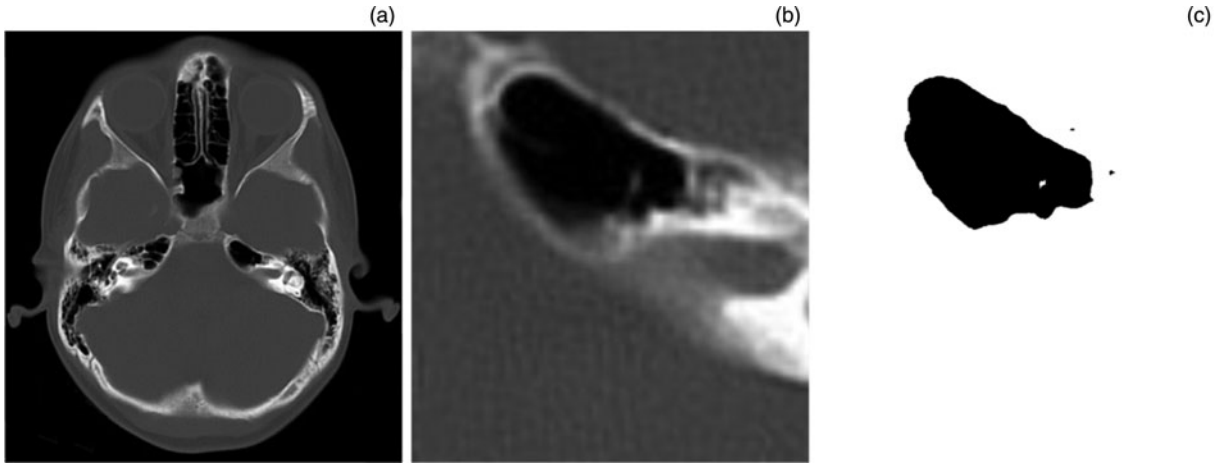


Fig. 2. Example of image analysis using a computed tomography (CT) head scan. (a) Raw image of an axial CT head scan. (b) The isolated image of the petrous apex in 8-bit. (c) Air cells of the apex isolated by altering the image colour threshold.

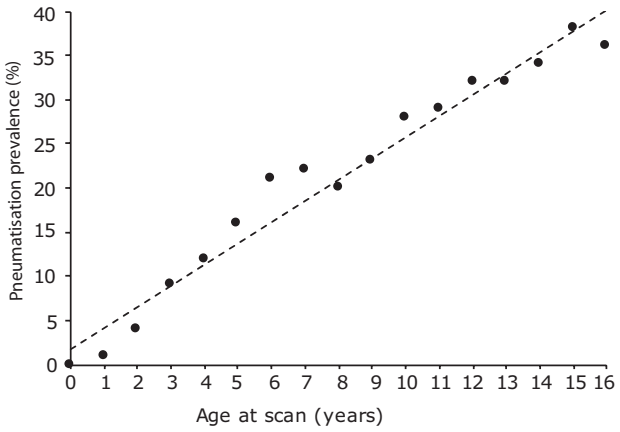


Fig. 3. Percentage of patients with petrous apex pneumatisation at each year of age.

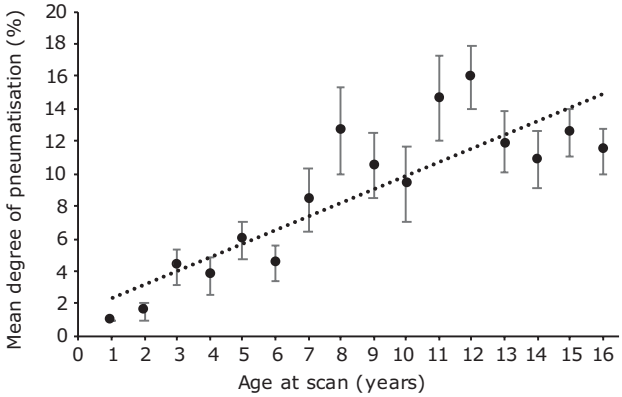


Fig. 4. Mean degree of petrous apex pneumatisation for each age group. Error bars show standard error of the mean.

(357 out of 1700 patients). Of the patients with petrous apex pneumatisation, 50.4 per cent had unilateral pneumatisation and 49.6 per cent had bilateral pneumatisation.

Age data

The prevalence of pneumatisation for each age group can be seen in Figure 3. A Spearman's rank-order correlation determined that there was a very strong, positive relationship between age and the percentage of patients with pneumatisation, which was statistically significant ($r_s = 0.990$, $p < 0.001$). No patients under the age of one year had petrous apex pneumatisation, while 38.0 per cent of 15-year-old patients had petrous apex pneumatisation.

For those with pneumatisation, a Spearman's rank-order correlation was performed to determine the relationship between the age at which the scans were taken and the degree of petrous apex pneumatisation (as a percentage of total bone volume). There was a weak positive relationship between these variables, which was statistically significant ($r_s = 0.319$, $p < 0.001$); this is reflected in Figure 4.

Sex data

Males and females had a similar prevalence of petrous apex pneumatisation (21.4 per cent and 20.4 per cent respectively, Table 1). A chi-square test of independence found no significant association between the presence of pneumatisation and gender (χ^2 (1) = 0.290, $p = 0.591$).

Table 1. Prevalence of petrous apex pneumatisation in male and female subgroups

Sex	Study population total (*n* (%))	Pneumatisation prevalence (*n* (%))
Female	683 (40.2)	139 (20.4)
Male	1017 (59.8)	218 (21.4)

Males and females also had a similar average degree of petrous apex pneumatisation in each age group. A Spearman's rank-order correlation found a weak positive correlation for both males ($r_s = 0.282$, $p < 0.001$) and females ($r_s = 0.376$, $p < 0.001$).

Ethnicity data

The ethnicity groups analysed were those used by the New Zealand census. The highest prevalence of petrous apex pneumatisation was found in the Latin American, Middle Eastern and African group, of 40.6 per cent; however, this group only contained 32 participants and contained a variety of ethnicities. All other groups had a prevalence of between 19 per cent and 25 per cent (Table 2).

A chi-square test of independence was used to compare the presence of pneumatisation for different ethnicities. There was

https://doi.org/10.1017/S0022215120001681 Published online by Cambridge University Press

Table 2. Prevalence of petrous apex pneumatisation in ethnic subgroups

Ethnicity	Study population total (*n* (%))	Pneumatisation prevalence (*n* (%))
European	803 (47.2)	164 (20.4)
Pacific Peoples	338 (19.9)	67 (19.8)
Maori	324 (19.1)	62 (19.1)
Asian	203 (11.9)	51 (25.1)
Latin American, Middle Eastern & African	32 (1.9)	13 (40.6)

Table 3. Communicating tracts between petrous apex air cells and rest of aerated temporal bone

Communicating tracts	Study population total (*n* (%))
Anterior to otic capsule	213 (59.7)
Supralabyrinthine	199 (55.7)
Posteromedial to otic capsule	145 (40.6)
Infralabyrinthine	143 (40.1)
Subarcuate	138 (38.7)

a significant association between these variables (χ^2 (4) = 10.631, $p < 0.05$). However, when the Latin American, Middle Eastern and African group was excluded, there was no significant association between the presence of petrous apex pneumatisation and ethnicity (χ^2 (3) = 3.101, $p = 0.376$).

Communicating tracts

Communicating tracts were identified in 84.3 per cent of patients with petrous apex pneumatisation (301 out of 357) (Table 3). The most common tract identified was communicating with the mastoid system anterior to the otic capsule.

Discussion

Petrous apex pneumatisation in the paediatric population remains under studied. Previous studies analysing petrous apex pneumatisation have typically excluded children, resulting in a paucity of data on the epidemiology and development of the phenomenon.

- Petrous apex pneumatisation likely results from positive air pressures transmitted though Eustachian tube from the nasopharynx
- Communicating tracts between petrous air cells and the remaining middle-ear system may contribute to further pneumatisation
- Petrous apex pneumatisation prevalence was 21 per cent in this paediatric population; prevalence and degree of pneumatisation increased with age
- Sex and ethnicity did not affect degree or prevalence of petrous apex pneumatisation in children
- Communicating tracts were common when pneumatisation was present; the most prevalent configuration was anterior to otic capsule
- Petrous apex pneumatisation has diagnostic and procedural significance

The prevalence of 21.0 per cent was in keeping with studies of petrous apex pneumatisation prevalence in adults, which report prevalence values of between 11 per cent and 40 per cent.[9,14–16] A previous investigation found evidence of apex pneumatisation in 3 per cent of their study population of 29 New Zealand children.[22] The difference in petrous apex pneumatisation prevalence between that study and our own may be due to variations in sample population and size.

When petrous apex pneumatisation occurs bilaterally, it does not appear to start symmetrically. Approximately half of the patients with petrous apex pneumatisation in our study population had unilateral air cells (49.6 per cent). In previous studies of adults, bilateral occurrence was more common; symmetrical pneumatisation with asymmetric patterns of aeration was a relatively rare occurrence at 4–7 per cent.[3,17,18] The relative commonality of unilateral pneumatisation in this paediatric population compared to those of adults may be an indication that pneumatisation is not initiated at the same time bilaterally. Moreover, the process of pneumatisation initiation and development may be independent of the contralateral side.

Age

As children progress through childhood and into adolescence, they are more likely to have petrous apex pneumatisation, based on our findings. A previous study of 29 paediatric CT scans found evidence of pneumatisation occurring in a child as young as five years.[22] In our study, the youngest child with evidence of petrous apex pneumatisation was a one-year-old female, with 1 per cent of her petrous apices being pneumatised. The extent of pneumatisation was also found to vary with age in a study of 299 CT scans, with younger age being associated with greater pneumatisation; however, that study did not focus on children, with the median age of patients being 50 years (interquartile range, 33–63 years).[27] It is unclear from these data why younger age was associated with greater pneumatisation in the adult population. Further investigation into petrous apex pneumatisation development later in life is warranted.

Unlike the mastoid air cell complex, in which pneumatised air cells are present at birth,[5,6] there was no evidence of petrous apex pneumatisation having been initiated pre-birth in our study population, as the youngest participant with petrous apex pneumatisation in this series was one year of age. It is difficult to draw conclusions on the typical age of onset of petrous apex pneumatisation in children; however, the prevalence increases throughout childhood. This is possibly a result of longer exposure to hypothesised contributing factors such as positive nasopharyngeal pressures, and invaginations of the middle meatus and mastoid complex, as discussed in previous studies.[2,4,10,11] The degree of pneumatisation does appear to become more varied with age, possibly reflecting varying ages of onset, rates and degrees of pneumatisation.

Of those patients with petrous apex pneumatisation, 84 per cent had some form of visible communicating tract connecting the air cells to the rest of the aerated temporal bone. Tracts have been found in as many as 86 per cent of adult temporal bones with petrous apex pneumatisation.[9] Such tracts have also been observed previously in paediatric CT head scans.[22] In our study population, the most common communicating tracts were found anterior to the otic capsule. The presence of tracts communicating with the rest of the aerated temporal bone further highlights the hypothesised role of invagination of the petrous temporal bone in petrous apex pneumatisation formation and the potential implications of these tracts in the spread of disease.

https://doi.org/10.1017/S0022215120001681 Published online by Cambridge University Press

Sex

A study evaluating the degree of petrous temporal bone aeration in 299 adult CT head scans using a subjective scoring system found a significant association between petrous apex pneumatisation and age and sex, with the male participants having significantly more extensive pneumatisation; however, the median age of participants in that study was 50 years.[27] We found no significant difference in the prevalence or degree of petrous apex pneumatisation between males and females. As children reach full maturity, these differences between sexes may develop, but this is unclear from our case series.

Ethnicity

Petrous apicitis has been found to occur in 1 in 100 000 cases of otitis media in children.[28] In a New Zealand context, there are no published data on the incidence of the disorder except one case report involving an 11-year-old Maori female.[29] In New Zealand, Maori have a higher incidence of suppurative middle-ear disease when compared to other populations in New Zealand,[30] with Maori and Pacific Islanders having higher rates of hospitalisation with acute otitis media.[31] Previous studies have hypothesised poor aeration of the temporal bone as a risk factor for suppurative temporal bone disease,[32] and petrous apex pneumatisation is the result of a well-ventilated otomastoid air cell system;[8] however, we found the prevalence and extent of petrous apex aeration to be comparable between ethnic groups.

Clinical Relevance

Understanding the probability of petrous apex pneumatisation has both diagnostic and procedural significance. Diseases such as acute otitis media, cholesteatoma and cholesterol granuloma are unlikely to affect the petrous apex without pneumatisation.[9,10,19] This study suggests that a relatively high proportion of the paediatric population, over 20 per cent, may be at risk of petrous apex disease. Alternatively, if the patient is under one year of age, petrous apex disease should be lower down in the differential diagnosis. As the prevalence and extent of pneumatisation increases with age, patients in later childhood are at a higher risk of developing these diseases. Once the degree of pneumatisation is known, this knowledge affects surgical planning. For example, when performing a subtotal petrosectomy with blind sac closure, the degree of petrous apex pneumatisation affects the extent of temporal bone resection.[22]

Limitations

High-resolution CT scanning is not typically used for neuroimaging in children in New Zealand because of radiation exposure, unless clinically indicated, often as a result of temporal bone or otological disease. The 4 mm thickness between slices meant an assumption had to be made that there was no variability in air cell area between slices that might affect the accuracy of the volume calculations. Rotation of the head in any plane could alter the air cell area seen in each slice, as is the case in any CT imaging. Nevertheless, these results have been assessed largely in relative terms, with an emphasis on the prevalence or degree of pneumatisation as opposed to absolute values. Furthermore, communicating tracts between petrous apex cells and the rest of the temporal bone may be more common in patients with petrous apex pneumatisation, and just not radiologically visible on the scans examined.

Structures inherently embedded in the petrous apex, such as the carotid artery in the inferior apex, were not accounted for in volume measurements, and thus contributed to the measurement of bone volume. This, however, would not have an effect on the proportion of the petrous apex that is pneumatised.

Finally, as the study participants had required a CT head scan to investigate intracranial pathology, the population may not reflect the healthy New Zealand paediatric population in its entirety.

Conclusion

As diseases of the petrous apex have previously been found to occur almost exclusively in pneumatised petrous temporal bones,[9] there is clinical utility in understanding the patterns of petrous apex pneumatisation in the paediatric population. This is one of the largest case series of its kind. Petrous apex pneumatisation becomes increasingly prevalent and extensive throughout childhood and early adolescence. This is likely due to a variety of factors, including exposure to positive nasopharyngeal pressures and invaginations from air cells in the rest of the temporal bone throughout childhood. There does not appear to be a predominance based on sex or ethnicity. Communicating tracts are seen in the majority of paediatric patients with petrous apex pneumatisation, most commonly anterior to the otic capsule.

Competing interests. None declared

References

1 Hill CA, Richtsmeier JT. A quantitative method for the evaluation of three-dimensional structure of temporal bone pneumatization. *J Hum Evol* 2008;**55**:682–90
2 Lee DH, Kim MJ, Lee S, Choi H. Anatomical factors influencing pneumatization of the petrous apex. *Clin Exp Otorhinolaryngol* 2015;**8**:339–44
3 Virapongse C, Sarwar M, Bhimani S, Sasaki C, Shapiro R. Computed tomography of temporal bone pneumatization: 1. Normal pattern and morphology. *AJR Am J Roentgenol* 1985;**145**:473–81
4 Kim J, Song SW, Cho JH, Chang KH, Jun BC. Comparative study of the pneumatization of the mastoid air cells and paranasal sinuses using three-dimensional reconstruction of computed tomography scans. *Surg Radiol Anat* 2010;**32**:593–9
5 Diamant M. Pneumatization of the mastoid bone. *J Laryngol Otol* 1958;**72**:343–64
6 Allam AF. Pneumatization of the temporal bone. *Ann Otol Rhinol Laryngol* 1969;**78**:49–64
7 Rubensohn G. Mastoid pneumatization in children at various ages. *Acta Otolaryngol* 1965;**60**:11–14
8 Shinnabe A, Hara M, Hasegawa M, Matsuzawa S, Kanazawa H, Kanazawa T *et al*. Differences in middle ear ventilation disorders between pars flaccida and pars tensa cholesteatoma in sonotubometry and patterns of tympanic and mastoid pneumatization. *Otol Neurotol* 2012;**33**:765–8
9 Lindsay JR. Petrous pyramid of temporal bone. *Arch Otolaryngol* 1940;**31**:231–55
10 Radhakrishnan R, Son HJ, Koch BL. Petrous apex lesions in the pediatric population. *Pediatr Radiol* 2014;**44**:325–39
11 Curtin HD, Som PM. The petrous apex. *Otolaryngol Clin North Am* 1995;**28**:473–96
12 Jen A, Sanelli PC, Banthia V, Victor JD, Selesnick SH. Relationship of petrous temporal bone pneumatization to the eustachian tube lumen. *Laryngoscope* 2004;**114**:656–60
13 Schmalfuss IM. Petrous apex. *Neuroimaging Clin N Am* 2009;**19**:367–91
14 Grant IL, Welling DB, Oehler MC, Baujan MA. Transcochlear repair of persistent cerebrospinal fluid leaks. *Laryngoscope* 1999;**109**:1392–6
15 Hindi K, Alazzawi S, Raman R, Prepageran N, Rahmat K. Pneumatization of mastoid air cells, temporal bone, ethmoid and sphenoid sinuses. Any correlation? *Indian J Otolaryngol Head Neck Surg* 2014;**66**:429–36

https://doi.org/10.1017/S0022215120001681 Published online by Cambridge University Press

16 Cinamon U. The growth rate and size of the mastoid air cell system and mastoid bone: a review and reference. *Eur Arch Otorhinolaryngol* 2009;**266**:781–6
17 Roland PS, Meyerhoff WL, Judge LO, Mickey BE. Asymmetric pneumatization of the petrous apex. *Otolaryngol Head Neck Surg* 1990;**103**:80–8
18 Moore KR, Harnsberger HR, Shelton C, Davidson HC. 'Leave me alone' lesions of the petrous apex. *AJNR Am J Neuroradiol* 1998;**19**:733–8
19 Chapman PR, Shah R, Curé JK, Bag AK. Petrous apex lesions: pictorial review. *AJR Am J Roentgenol* 2011;**196**:26–37
20 Arriaga MA. Petrous apex effusion: a clinical disorder. *Laryngoscope* 2006;**116**:1349–56
21 Wanna GB, Dharamsi LM, Moss JR, Bennett ML, Thompson RC, Haynes DS. Contemporary management of intracranial complications of otitis media. *Otol Neurotol* 2010;**31**:111–17
22 McKay-Davies I, Selvarajah K, Neeff M, Sillars H. The importance of petrous apex and peri-carotid pneumatisation in subtotal petrosectomy and blind sac closure: a radiological study. *J Laryngol Otol* 2018;**132**:698–702
23 Starship. CT - Head, Stealth and Anatomics XCARE. In: https://www.starship.org.nz/guidelines/ct-head-stealth-and-anatomics-xcare/ [20 July 2020]
24 Park MS, Yoo SH, Lee DH. Measurement of surface area in human mastoid air cell system. *J Laryngol Otol* 2000;**114**:93–6
25 Schindelin J, Arganda-Carreras I, Frise E. Fiji: an open-source platform for biological-image analysis. *Nat Methods* 2012;**9**:676–82
26 Swarts JD, Doyle BM, Doyle WJ. Surface area-volume relationships for the mastoid air cell system in adult humans. *J Laryngol Otol* 2011;**125**:580–4
27 Tan AD, Ng JH, Lim SA, Low DY, Yuen HW. Classification of temporal bone pneumatization on high-resolution computed tomography: prevalence patterns and implications. *Otolaryngol Head Neck Surg* 2018;**159**:743–9
28 Goldstein NA, Casselbrant ML, Bluestone CD, Kurs-Lasky M. Intratemporal complications of acute otitis media in infants and children. *Otolaryngol Head Neck Surg* 1998;**119**:444–54
29 Rossor TE, Anderson YC, Steventon NB, Voss LM. Conservative management of Gradenigo's syndrome in a child. *BMJ Case Rep* 2011;**2011**:bcr0320113978
30 Johnston J, McLaren H, Mahadevan M, Douglas RG. Surgical treatment of otitis media with effusion in Maori children. *ANZ J Surg* 2018;**88**:1141–4
31 McCallum J, Craig L, Whittaker I, Baxter J. Ethnic differences in acute hospitalisations for otitis media and elective hospitalisations for ventilation tubes in New Zealand children aged 0–14 years. *N Z Med J* 2015;**128**:10–20
32 Holmquist J. Middle ear ventilation in chronic otitis media. *Arch Otolaryngol* 1970;**92**:617–23

https://doi.org/10.1017/S0022215120001681 Published online by Cambridge University Press